

Immunohistochemical Analysis of Tn Neoantigen Expression in Colorectal Adenocarcinoma and Precursor Lesions

Gabrielle E. Dombek

Beth Israel Deaconess Medical Center, Harvard Medical School

Ana Sofia Ore

Beth Israel Deaconess Medical Center, Harvard Medical School

Jane Cheng

Beth Israel Deaconess Medical Center, Harvard Medical School

Yasuyuki Matsumoto

Beth Israel Deaconess Medical Center, Harvard Medical School

Jonathan N. Glickman

Beth Israel Deaconess Medical Center, Harvard Medical School

Aaron Fleishman

Beth Israel Deaconess Medical Center, Harvard Medical School

Jamie Heimburg-Molinaro

Beth Israel Deaconess Medical Center, Harvard Medical School

Vitaliy Y. Poylin

Northwestern Medicine

Anne Fabrizio

Beth Israel Deaconess Medical Center, Harvard Medical School

Thomas Cataldo

Beth Israel Deaconess Medical Center, Harvard Medical School

Evangelos Messaris

Beth Israel Deaconess Medical Center, Harvard Medical School

Richard D. Cummings (✉ rcummin1@bidmc.harvard.edu)

Beth Israel Deaconess Medical Center, Harvard Medical School

Research Article

Keywords: Tn antigen, STn antigen, Colorectal Cancer, Transitional Margin, Immunohistochemistry, Anti-Tn antibody

Posted Date: May 12th, 2022

DOI: <https://doi.org/10.21203/rs.3.rs-1606130/v1>

License:     This work is licensed under a Creative Commons Attribution 4.0 International License.

[Read Full License](#)

Abstract

Background

The Tn neoantigen (CD175) is an O-glycan expressed in various types of human adenocarcinomas, including colorectal cancer (CRC), though prior studies have relied heavily upon poorly characterized in-house generated antibodies and lectins. In this study, we explored Tn expression in CRC using ReBaGs6, a well-characterized recombinant murine antibody with high specificity for clustered Tn antigen.

Methods

Using well-defined monoclonal antibodies, expression patterns of Tn and sialylated Tn (STn) antigens were characterized by immunostaining in CRC, in matched peritumoral [transitional margin (TM)] mucosa, and in normal colonic mucosa distant from the tumor, as well as in adenomas. *Vicia villosa* agglutinin lectin was used to detect terminal GalNAc expression. Histo-scoring (H scoring) of staining was carried out, and pairwise comparisons of staining levels between tissue types were performed using paired samples Wilcoxon rank sum tests, with statistical significance set at 0.05.

Results

While minimal intracellular Tn staining was seen in normal mucosa, significantly higher expression was observed in both TM mucosa ($p < 0.001$) and adenocarcinoma ($p < 0.001$). This pattern was reflected to a lesser degree by STn expression in these tissue types. Interestingly, TM mucosa demonstrates a Tn expression level even higher than that of the adenocarcinoma itself ($p = 0.019$). Colorectal adenomas demonstrated greater Tn and STn expression relative to normal mucosa ($p < 0.001$ and $p = 0.012$, respectively).

Conclusions

In summary, CRC is characterized by alterations in Tn/STn antigen expression in neoplastic epithelium as well as peritumoral benign mucosa. Tn/STn antigens are seldom expressed in normal mucosa. This suggests that TM mucosa, in addition to CRC itself, represents a source of glycoproteins rich in Tn that may offer future biomarker targets.

Introduction:

Adenocarcinoma of the colorectum (CRC) is the third leading cause of cancer-related death in the United States as well as worldwide (1). This is due in large part to discovery at advanced stages of disease, with only 39% of patients being diagnosed at a localized disease stage (2). Histopathologic evaluation of endoscopically sampled colonic lesions has thus come to play a critical role in the accurate and

expedient diagnosis of CRC. CRC develops through the progressive transformation of the colonic mucosa from normal to dysplastic precursor lesion and ultimately to malignancy. The morphologic and molecular genetic stages in this progression are increasingly well characterized (3, 4). Alterations in glycan processing of membrane glycoproteins in CRC have been appreciated for some time (5–7), but the exact sequence of glycan changes, and relationship to early stages in carcinogenesis, are less well understood.

Under physiologic circumstances, O-linked glycosylation is a universal post-translational modification, and abnormalities in O-glycosylation have been described in many carcinomas, including CRC (7, 8). Among the O-glycan changes associated with CRC is the expression of specific, abnormally truncated glycans (9), such as the Tn neoantigen (CD175, GalNAc α 1-O-Ser/Thr) and its sialylated form sialyl Tn (STn) (CD175s, Neu5Ac α 2-6GalNAc α 1-O-Ser/Thr). These are tumor-associated carbohydrate antigens (TACAs) which have been identified in a broad spectrum of adenocarcinomas including CRC (10, 11).

The Tn antigen is a precursor structure biosynthesized in the Golgi apparatus by a family of twenty different polypeptide-N-acetylgalactosaminyltransferases (ppGalNAc-Ts), which transfer GalNAc from the donor UDP-GalNAc to a Ser or Thr residue in glycoproteins. The Tn antigen subsequently serves as the common core to which glycans are extended first by the T-synthase and its private molecular chaperone Cosmc to form primarily core 1 structures (Gal β 1-3GalNAc α 1-O-Ser/Thr, the T or TF antigen), which are precursors to branched core 2 structures; other O-glycans in colorectal glycoproteins include core 3 and core 4 O-glycans (12–14).

In most healthy tissues, the Tn antigen does not accumulate due to its complete conversion to extended O-glycans. In pathologic states including various malignancies, however, increased expression of the Tn and STn antigens has been correlated with tumor progression, metastasis, and poor prognosis (15).

Patterns of Tn antigen expression in CRC have been assessed historically using GalNAc-binding lectins, such as *Vicia villosa* agglutinin (VVA) and *Helix pomatia* agglutinin (HPA), or with antibodies that are often inadequately characterized for specificity (12). These approaches have shown elevated but variable Tn expression in CRC, in up to 90% of tumors, with STn antigen expression paralleling that of the Tn antigen (16–18). However, very few studies have directly compared paired tumor and normal colorectal mucosa from the same individual. Instead, they have used samples from healthy subjects as control tissue and therefore lack internal controls (10).

Prior investigation of Tn expression in paired tumor and normal colorectal tissue samples has also been conducted using the anti-Tn monoclonal IgM BaGs6 (CA3638) which was obtained from the ascites of mice immunized with Tn-expressing cells. BaGs6 has been described as recognizing glycoconjugates containing GalNAc α 1-O-Ser/Thr but not blood group A or similar glycans terminating in GalNAc, though its formation is experimentally variable due to the nature of the use of unmodified mouse ascites (19, 20). The Tn antigen has been detected using this reagent in over 90% of CRC, seldom in normal colorectal tissue, and to some degree in histologically normal-appearing peritumoral mucosa, though too few peritumoral samples have been examined to establish definitive Tn expression patterns (18).

We generated a recombinant antibody derived from BaGs6 and produced it in both a recombinant murine IgM form (ReBaGs6) and a human IgG1 form (Remab6) (21). ReBaGs6 is recombinant expressed in human HEK293 cells and provides a reagent with remarkably high affinity and specificity for clustered Tn antigen. This has been previously validated using a Tn glycopeptide microarray containing various peptides with one or more Tn antigens, including peptides modeled to mimic the hinge region of human IgA1; while ReBaGs6 demonstrated high affinity for di- and tri-Tn structures on mucin-derived glycopeptides, it only weakly bound to glycopeptides modeled after IgA1 and other non-Tn terminal GalNAc structures such as blood group A glycans (21). Additionally, ReBaGs6 has demonstrated efficacy in immunohistochemical applications. While binding of ReBaGs6 was not observed in normal murine intestinal tissues, extensive staining was observed in tissues from mice engineered to express Tn antigen via intraepithelial knockout of *COSMC* (*C1GaIT1C1*), which encodes an essential chaperone required for elaboration of O-glycans under physiologic circumstances (21).

The objective of this study is therefore to provide the first detailed immunohistochemical analysis of Tn and STn expression patterns in CRC, and in matched benign peri-tumoral colonic mucosa, and mucosa distant from the tumor, using these well-defined monoclonal antibodies, with comparison to VVA lectin staining.

Materials And Methods:

Human specimens

Human tissue samples were obtained both from 12 prospectively enrolled patients and retrospectively from the archived specimens of 36 patients. For prospectively obtained tissue samples, harvest was conducted using freshly obtained colorectal resection specimens from patients undergoing surgical resection at BIDMC (example shown in Fig. 1). For the 9 patients with CRC, samples were taken from representative portions of the tumor (1–3 samples), normal appearing mucosa at the edge of the tumor (peritumoral), and normal mucosa distant from the tumor (> 3cm away). For 4 of these specimens, adenomatous mucosa noted adjacent to CRC was also sampled. For the 3 patients with adenomatous polyps, samples were taken from the adenoma and distant normal tissue. All samples were immediately placed in 20% formaldehyde solution and underwent paraffin-embedding and processing by the institutional histology core.

For retrospective analysis, archival paraffin blocks were obtained from the Department of Anatomic Pathology (Beth Israel Deaconess Medical Center, Boston) and for each case, samples from both the gross CRC lesion itself and its matched distant normal tissue were analyzed. Additionally, for 13 of the cases, adenomatous tumor-adjacent tissue was examined. A subset of specimens was sampled randomly for control IHC staining with polyclonal mouse isotype IgM, IgG or VVA pre-incubated with free N-Acetyl-D-galactosamine (GalNAc), as appropriate.

The presence of adenocarcinoma, adenoma, and normal mucosa was confirmed by examination of H&E stained sections. For all specimens, the transitional margin (TM) mucosa was defined as histologically benign non-dysplastic colorectal mucosa located within 1 millimeter away of neoplastic cells. TM tissue was available for analysis in the tissue samples of all of the 9 patients enrolled prospectively and in 30 (86%) of the retrospective archival 35 CRC cases. Among archived cases, CRC lesion tissue was unavailable for 1 case, and matched distant normal tissue was unavailable for 1 case. Usage of all specimens was reviewed and approved by the BIDMC Human Subjects Institutional Review Board (IRB) with informed consent from patients where appropriate and samples were de-identified.

Immunohistochemistry (IHC)

Tissue sections were deparaffinized, rehydrated, and washed with water. Antigen retrieval was done by heating slides in a pressure cooker for 3 min in citrate buffer (10 mM trisodium citrate, pH 6.0). After cooling down at room temperature, tissue sections were incubated with 3% hydrogen peroxide (Cat#216763, Sigma) and then blocked with 10% goat serum (Cat#16210064, Gibco) or 10% bovine serum albumin (Cat#BP1600-1, Fraction V, Fisher Scientific) in Tris-buffered saline with 0.1% Tween-20 (TBST). Tissue sections were then incubated with primary antibodies at 4°C overnight, followed by HRP-conjugated goat anti-mouse IgM (Cat#115-035-075, Jackson ImmunoResearch), or anti-mouse IgG (Cat#115-035-062, Jackson ImmunoResearch) secondary antibodies at 1:200 dilution in TBST at room temperature for 1 h. Primary antibodies used in this study included those against Tn antigen (ReBaGs6, mouse IgM [2 µg/mL] (21) and STn antigen (TAG-72, mouse IgG [1 µg/mL], Cat#sc-20042, Santa Cruz). Additionally, biotinylated *Vicia villosa* Lectin [2 µg/mL] (Cat#B-1235, Vector Laboratories) was used for primary detection, and HRP-conjugated streptavidin (Cat#SA-5014, Vector Laboratories diluted at 1:200 in TBST) was applied as secondary reagent. Negative control staining in a randomly selected subset of specimens was carried out using polyclonal isotype mouse IgM [2 µg/mL] (Cat# M31507, Thermo Fisher Scientific), polyclonal isotype mouse IgG [1 µg/mL] (Cat#1033-05, Southern Biotech), and VVA pre-incubated with free N-Acetyl-D-galactosamine (GalNAc) monosaccharide (Cat#MA04390, Biosynth Carbosynth Ltd., diluted to 100 mM at final concentration), respectively. Signals were visualized by incubating sections with Aminoethylcarbazole (AEC) substrate solution (Cat#001122, Invitrogen), and cell nuclei were counterstained with hematoxylin (Cat#MHS32, Sigma). Whole tissue sections were mounted in CLEAR-MOUNT solution (Cat#17985-15, Electron Microscopy Sciences) and reviewed by microscopy. Slide images were analyzed and photographed using SlideAtlas, a high-performance web-based client-server system for digital pathology.

Histopathology evaluation

Each cell population (invasive adenocarcinoma (CRC); transitional mucosa adjacent to carcinoma; adenomatous mucosa; normal mucosa distant from tumor) was scored independently. Intracellular staining intensity was graded from 0 (no staining) to 3+ (intense staining) following which a Histo-score (H score) ranging from 0 to 300 was calculated for each cell type using the following formula: $[0 \times (\% \text{ cells } 0) + 1 \times (\% \text{ cells } 1+) + 2 \times (\% \text{ cells } 2+) + 3 \times (\% \text{ cells } 3+)]$ (22).

Statistical analysis

Paired sample Wilcoxon rank sum tests were used to compare staining H scores between cell type categories; CRC cells, TM cells, and distant normal cells were compared, as were adenoma cells and distant normal cells, respectively. All tests were two-sided, and p-values less than 0.05 were considered statistically significant.

Results:

Tissue samples from a total of 45 CRC patients were analyzed, including 9 from prospectively enrolled patients and 36 retrospectively from archived specimens. Among these, samples from 18 (38%) patients also contained adenomatous tissue. Prospectively collected tissue samples from an additional 3 patients with adenomas were also analyzed. Demographic and clinicopathologic data are presented in Table 1.

Table 1
Clinicopathologic Data.

	CRC n = 45	Adenoma n = 21
Enrollment		
Retrospective	36 (80)	18 (86)
Prospective	9 (20)	3 (14)
Age at surgery (yrs)	60 (54–70)	63 (55–72)
Gender	23 Male (51) 22 Female (49)	12 Male (57) 9 Female (43)
Tumor site		
Colon	35 (78)	17 (80)
Rectum	10 (22)	4 (20)
Gross tumor size (cm)	3 (2.6–5.5)	2.8 (1.7–5.5)
Histopathologic Features		
Well differentiated/low grade	38 (84)	16 (76)
Poorly differentiated/high grade	4 (9)	5 (24)
Mixed	2 (4)	-

Data presented as n (%) or median (interquartile range).

	CRC n = 45	Adenoma n = 21
Staging		
T Stage		
T0	0	
T1	8 (18)	21 (100)
T2	7 (16)	
T3	23 (51)	
T4	7 (16)	
N Stage		
N0	25 (56)	
N1	10 (22)	-
N2	10 (22)	
M Stage		
M0	38 (80)	
M1a	7 (20)	-
M1b/1c	0	
Neoadjuvant therapy	10 (22)	-
Data presented as n (%) or median (interquartile range).		

Tn Antigen Expression

In colorectal adenocarcinoma patients, the majority of tumors (42/43) were positive for Tn antigen as assessed by ReBaGs6 staining (median intracellular H score of 40, range 0-210), and 32/39 foci of mucosa in the transitional margin were also positive (median H score 92.5, range 0-270) (Fig. 2A). Intracellular Tn expression was significantly higher in both TM mucosa ($p < 0.001$) and adenocarcinoma ($p < 0.001$) (Fig. 3-A1, B, C, D), compared to distant normal mucosa (16/41 patients positive, median H score 0, range 0–70). (Fig. 3-E). Furthermore, TM mucosa demonstrates a Tn expression level significantly elevated relative to adenocarcinoma ($p = 0.019$). A representative tissue staining with ReBaGs6 and hematoxylin is presented, highlighting the distinct staining of TM areas (Fig. 3-A1, B). In contrast, the staining level in adenomatous epithelium (18/20 cases positive; median intracellular H score 40; range 0-240) was also higher than that of paired normal tissue (Fig. 3-D, Fig. 2B). Immunostaining

using negative control antibodies in a randomly selected subset of specimens yielded negligible staining (Fig. 3-A2).

STn Antigen Expression

Expression of the STn antigen was assessed using TAG-72, murine IgG1 hybridoma-derived antibody (B72.3) (23). Staining for STn antigen was present in 30/43 adenocarcinomas (median intracellular H score 10, range 0-160), in 27/41 foci of TM mucosa (median intracellular H score 10, range 0-192). (Fig. 4A). The STn expression level in TM mucosa not significantly different from that of adenocarcinoma ($p = 0.11$). In contrast, TAG-72 staining was observed in only 2 of 43 examples of distant normal mucosa (median score 0, range 0–40) (Fig. 5-C), a level significantly lower than both TM mucosa ($p < 0.001$) and adenocarcinoma ($p < 0.001$) (Fig. 5-A1, A2, B). Analysis of TAG-72 staining was found in 8/19 adenomas the median intracellular H score in adenomatous cells of 0 (range 0-155)(Fig. 4B). As noted before, the normal mucosa was largely negative for TAG-72 (1/19 cases positive, median H score 0, mean H score 4, range 0). A subset of specimens was stained with negative control antibodies and these yielded negligible staining.

Terminal GalNAc Expression

All adenocarcinomas were positive for staining with VVA, a marker of terminal GalNAc expression, as also may occur on blood group A antigens (median H score 30, range 5-190), as were nearly all foci of TM mucosa (41/42 positive, median H score 72.5, range 0-218), and all examples of distant normal mucosa (median H score 110, range 30–240) (Fig. 6A). The level of staining in normal mucosa (Fig. 7-D) was significantly greater than both TM mucosa (Fig. 7-A, B) ($p = 0.018$) and adenocarcinoma (Fig. 7-C) ($p < 0.001$). TM mucosa also demonstrated significantly elevated staining relative to adenocarcinoma ($p < 0.001$). Analysis of VVA staining in adenomas demonstrated a median intracellular H score of 68.5 (range 5-190) in adenomatous cells (Fig. 7-E), which was significantly lower than that of paired normal tissue (median H score 120, range 60–240, $p = 0.0013$)(Fig. 6B). A subset of specimens was sampled randomly to undergo negative control IHC staining, and these yielded negligible staining.

Discussion:

Our study characterizes Tn and STn expression patterns in colorectal adenocarcinomas and adenomas, as compared to distant normal mucosal tissue sampled from the same patients. Minimal intracellular Tn staining was observed in normal mucosa, while higher Tn expression was observed in both TM mucosa and in adenocarcinoma, a pattern that to a lesser degree was reflected by STn expression in these tissue types. Notably, TM mucosa demonstrates a Tn expression level significantly higher than that of the adenocarcinoma itself. Colorectal adenomas demonstrated greater Tn and STn expression relative to normal mucosa. Tn and STn antigens were seldom observed in normal mucosa.

The histologic evolution of CRC is complex, as is the resulting architecture of the tumor; while a majority of tumors arise in the background of pre-existing benign adenomatous change, others arise de novo (24). The morphology of tumors is similarly variable, ranging from vegetative to flat and infiltrative, and gross

tumor specimen frequently contains regions of histologically normal-appearing or adenomatous tissue adjacent to malignant cells (24). The presence of multiple cell types in a given specimen can complicate the interpretation of immunohistochemical studies and underscores the value of detailed histopathologic analysis and correlation, which is lacking in much of the current literature (22). As a result, much of the current characterization of Tn antigen expression in colorectal tissue relies on descriptive or qualitative scoring (22, 25). In this study, we have utilized a systematic semi-quantitative approach to provide a more detailed histopathologic analysis of intracellular Tn antigen expression patterns by cell type.

In addition to formal histopathologic analysis, this study utilized ReBaGs6, a novel recombinant anti-Tn monoclonal murine IgM specific to clustered Tn antigen but which unlike VVA does not bind to other terminal α -linked GalNAc residues, such as blood group A glycans, to provide the first detailed immunohistochemical analysis of Tn expression in matched samples of adenocarcinoma, peritumoral transitional margin, and normal mucosa from the same patient (21). Immunohistochemistry for ReBaGs6 revealed Tn expression patterns in CRC that are to some degree similar to prior studies, which had demonstrated relatively high prevalence of Tn antigen in CRC using lectins and less well-defined antibodies (16, 18). Novel in our study, however, is the discovery of elevated levels of expression of Tn and STn antigens in benign peritumoral transitional margin (TM) mucosa, when compared to normal colonic mucosa more distant from the tumor and even to the adenocarcinoma itself. This finding establishes both the TM and adenocarcinomas candidate sources of Tn and STn-bearing glycoproteins, which may ultimately be detectable in the circulation and likely represent valuable potential biomarkers or antibody-based therapy targets (26) that are likely productive subjects for future study.

Some expression of Tn and STn was also seen in precursor adenomatous epithelium. Prior studies have also described increased expression of Tn and STn in these lesions, though the degrees of expression varied widely, from 50 to over 90%, and normal control tissue from the same patient was often not examined (27–30). Our findings may have important mechanistic implications with regard to the relationship of O-glycosylation aberrancies and malignant transformation in CRC; just as microenvironmental carcinogenic exposure promotes progression along the adenoma-carcinoma sequence, similar extrinsic factors may account for the acquired impairment in physiologic O-glycosylation pathways once an adenoma is already present (31). It is also likely that the microenvironmental milieu which promotes malignant transformation to CRC also promotes evasion of host immunity and thus confers metastatic potential; this suggests that the impairment of typical O-glycosylation pathways observed in transitional margin mucosa may result from the localized microenvironmental impact of CRC (32).

In this study, the detection of Tn and STn expression patterns in CRC and premalignant tissue was in large part made possible by the detailed cell-type specific histopathologic analysis used in this study, rather than estimation based on gross specimen classifications as has been done in prior studies (18). Our results also show that patterns of Tn expression in CRC and TM are largely reflected by similar trends in STn antigen expression, as has been described in existing literature (18, 33), though notably the levels of STn expression in CRC and TM tissue were not significantly different.

There are several notable limitations of this study. Among these are the relatively small sample size as well as the semi-quantitative nature of immunohistochemical stain evaluation. In addition, while specimens were sampled systematically and at multiple locations including within the tumors, the possibility of sampling error cannot be excluded.

The elucidation of these patterns is of potentially great clinical significance as it raises important mechanistic questions. While early alteration of Tn expression in preneoplastic epithelium may play a requisite role in malignant transformation, it is also possible that Tn expression changes result from the microenvironmental or paracrine effects of tumor on TM mucosa. Future expansion of this analysis may ultimately offer candidate Tn-positive glycoproteins that are unique to early cancer lesions and adenomatous precursor lesions.

The results of this study are based upon the use of the recombinant anti-Tn monoclonal murine IgM ReBaGs6, which is highly specific for clustered Tn structures and which has been well-characterized and sequenced (21), making it accessible and highly advantageous relative to less specific lectins or lab-engineered hybridomas that may be laborious to consistently reproduce.

Declarations:

Ethics approval and consent to participate

This study was reviewed by the Committee on Clinical Investigations (CCI), the appropriately authorized Institutional Review Board (IRB) and Privacy Board appointed to review research involving human subjects (IRB Protocol # 2018P000691). In their review, the IRB specifically considered the rights and welfare of the individual(s) involved; the appropriateness of methods used to secure informed consent; and the risks and potential benefits of the investigation. The study protocol was performed in accordance with the relevant guidelines.

Consent for publication

All authors have reviewed the manuscript in its final form and consent to its publication if accepted to *BMC Cancer*.

Availability of data and materials

The authors confirm that the data supporting the findings of this study are available within the article and its supplementary materials.

Competing interests

The authors have no conflicts of interest to disclose.

Funding

The Sandra & Richard Cummings Research Fellowship

Limited Project Grant from The American Society of Colon & Rectal Surgery

NIH R24GM137763

Authors' contributions

A.S.O., J.C., Y.M., J.H.M., and R.D.C. participated in study concept and design, development of methodology and writing, V.Y.P., A.Fa., E.M., and T.C., performed review and revision of the paper; G.E.D. and J.N.G. provided acquisition, analysis and interpretation of data, and A.FI. performed statistical analysis and interpretation; All authors read and approved the final paper.

Acknowledgements

We thank the Department of Colon and Rectal Surgery at Beth Israel Deaconess Medical Center for assistance in obtaining the surgical specimens used in this study.

References:

1. Siegel RL, Miller KD, Jemal A. Cancer statistics, 2020. *CA Cancer J Clin.* 2020;70(1):7–30.
2. Sharma KP, Grosse SD, Maciosek MV, Joseph D, Roy K, Richardson LC, et al. Preventing Breast, Cervical, and Colorectal Cancer Deaths: Assessing the Impact of Increased Screening. *Prev Chronic Dis.* 2020;17:E123.
3. Lee-Six H, Olafsson S, Ellis P, Osborne RJ, Sanders MA, Moore L, et al. The landscape of somatic mutation in normal colorectal epithelial cells. *Nature.* 2019;574(7779):532–7.
4. Cho KR, Vogelstein B. Genetic alterations in the adenoma–carcinoma sequence. *Cancer.* 1992;70(6 Suppl):1727–31.
5. Cervoni GE, Cheng JJ, Stackhouse KA, Heimbürg-Molinaro J, Cummings RD. O-glycan recognition and function in mice and human cancers. *Biochem J.* 2020;477(8):1541–64.
6. Holm M, Nummela P, Heiskanen A, Satomaa T, Kaprio T, Mustonen H, et al. N-glycomic profiling of colorectal cancer according to tumor stage and location. *PLoS One.* 2020;15(6):e0234989.
7. Stowell SR, Ju T, Cummings RD. Protein glycosylation in cancer. *Annu Rev Pathol.* 2015;10:473–510.
8. Venkitachalam S, Guda K. Altered glycosyltransferases in colorectal cancer. *Expert Rev Gastroenterol Hepatol.* 2017;11(1):5–7.
9. Ju T, Wang Y, Aryal RP, Lehoux SD, Ding X, Kudelka MR, et al. Tn and sialyl-Tn antigens, aberrant O-glycomics as human disease markers. *Proteomics Clin Appl.* 2013;7(9–10):618–31.
10. Kudelka MR, Ju T, Heimbürg-Molinaro J, Cummings RD. Simple sugars to complex disease–mucin-type O-glycans in cancer. *Adv Cancer Res.* 2015;126:53–135.

11. Ju T, Lanneau GS, Gautam T, Wang Y, Xia B, Stowell SR, et al. Human tumor antigens Tn and sialyl Tn arise from mutations in Cosmc. *Cancer Res.* 2008;68(6):1636–46.
12. Ju T, Otto VI, Cummings RD. The Tn antigen-structural simplicity and biological complexity. *Angew Chem Int Ed Engl.* 2011;50(8):1770–91.
13. Iwai T, Inaba N, Naundorf A, Zhang Y, Gotoh M, Iwasaki H, et al. Molecular cloning and characterization of a novel UDP-GlcNAc:GalNAc-peptide beta1,3-N-acetylglucosaminyltransferase (beta 3Gn-T6), an enzyme synthesizing the core 3 structure of O-glycans. *J Biol Chem.* 2002;277(15):12802–9.
14. Bennett EP, Mandel U, Clausen H, Gerken TA, Fritz TA, Tabak LA. Control of mucin-type O-glycosylation: a classification of the polypeptide GalNAc-transferase gene family. *Glycobiology.* 2012;22(6):736–56.
15. Fuster MM, Esko JD. The sweet and sour of cancer: glycans as novel therapeutic targets. *Nat Rev Cancer.* 2005;5(7):526–42.
16. Itzkowitz SH, Yuan M, Montgomery CK, Kjeldsen T, Takahashi HK, Bigbee WL, et al. Expression of Tn, sialosyl-Tn, and T antigens in human colon cancer. *Cancer Res.* 1989;49(1):197–204.
17. Oshikiri T, Miyamoto M, Morita T, Fujita M, Miyasaka Y, Senmaru N, et al. Tumor-associated antigen recognized by the 22-1-1 monoclonal antibody encourages colorectal cancer progression under the scanty CD8 + T cells. *Clin Cancer Res.* 2006;12(2):411–6.
18. Sun X, Ju T, Cummings RD. Differential expression of Cosmc, T-synthase and mucins in Tn-positive colorectal cancers. *BMC Cancer.* 2018;18(1):827.
19. Avichezer D, Springer GF, Schechter B, Arnon R. Immunoreactivities of polyclonal and monoclonal anti-T and anti-Tn antibodies with human carcinoma cells, grown in vitro and in a xenograft model. *Int J Cancer.* 1997;72(1):119–27.
20. Springer GF, Desai PR, Wise W, Carlstedt SC, Tegtmeyer H, Stein R, et al. Pancarcinoma T and Tn epitopes: autoimmunogens and diagnostic markers that reveal incipient carcinomas and help establish prognosis. *Immunol Ser.* 1990;53:587–612.
21. Matsumoto Y, Kudelka MR, Hanes MS, Lehoux S, Dutta S, Jones MB, et al. Identification of Tn antigen O-GalNAc-expressing glycoproteins in human carcinomas using novel anti-Tn recombinant antibodies. *Glycobiology.* 2020;30(5):282–300.
22. Fedchenko N, Reifenrath J. Different approaches for interpretation and reporting of immunohistochemistry analysis results in the bone tissue - a review. *Diagn Pathol.* 2014;9:221.
23. Xu M, Real FX, Welt S, Schussler MH, Oettgen HF, Old LJ. Expression of TAG-72 in normal colon, transitional mucosa, and colon cancer. *Int J Cancer.* 1989;44(6):985–9.
24. Ponz de Leon M, Di Gregorio C. Pathology of colorectal cancer. *Dig Liver Dis.* 2001;33(4):372–88.
25. McCarty KS, Jr., Miller LS, Cox EB, Konrath J, McCarty KS, Sr. Estrogen receptor analyses. Correlation of biochemical and immunohistochemical methods using monoclonal antireceptor antibodies. *Arch Pathol Lab Med.* 1985;109(8):716–21.

26. Campos D, Freitas D, Gomes J, Magalhaes A, Steentoft C, Gomes C, et al. Probing the O-glycoproteome of gastric cancer cell lines for biomarker discovery. *Mol Cell Proteomics*. 2015;14(6):1616–29.
27. Krishn SR, Kaur S, Smith LM, Johansson SL, Jain M, Patel A, et al. Mucins and associated glycan signatures in colon adenoma-carcinoma sequence: Prospective pathological implication(s) for early diagnosis of colon cancer. *Cancer Lett*. 2016;374(2):304–14.
28. Itzkowitz SH, Bloom EJ, Lau TS, Kim YS. Mucin associated Tn and sialosyl-Tn antigen expression in colorectal polyps. *Gut*. 1992;33(4):518–23.
29. Xu F, Fan C, Fan S, Liu F, Wen T, An G, et al. Expression profile of mucin-associated sialyl-Tn antigen in Chinese patients with different colorectal lesions (adenomas, carcinomas). *Int J Clin Exp Pathol*. 2015;8(9):11549–54.
30. Sorensen AL, Reis CA, Tarp MA, Mandel U, Ramachandran K, Sankaranarayanan V, et al. Chemoenzymatically synthesized multimeric Tn/STn MUC1 glycopeptides elicit cancer-specific anti-MUC1 antibody responses and override tolerance. *Glycobiology*. 2006;16(2):96–107.
31. Hill MJ, Morson BC, Bussey HJ. Aetiology of adenoma–carcinoma sequence in large bowel. *Lancet*. 1978;1(8058):245–7.
32. Nenkov M, Ma Y, Gassler N, Chen Y. Metabolic Reprogramming of Colorectal Cancer Cells and the Microenvironment: Implication for Therapy. *Int J Mol Sci*. 2021;22(12).
33. Vazquez-Martin C, Cuevas E, Gil-Martin E, Fernandez-Briera A. Correlation analysis between tumor-associated antigen sialyl-Tn expression and ST6GalNAc I activity in human colon adenocarcinoma. *Oncology*. 2004;67(2):159–65.

Figures

Figure 1

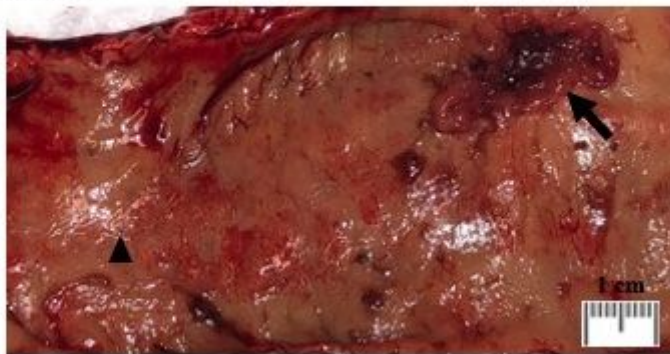

Figure 1

Surgical specimen, gross; upper rectum, rectal adenocarcinoma (arrow), distal normal mucosa (arrowhead).

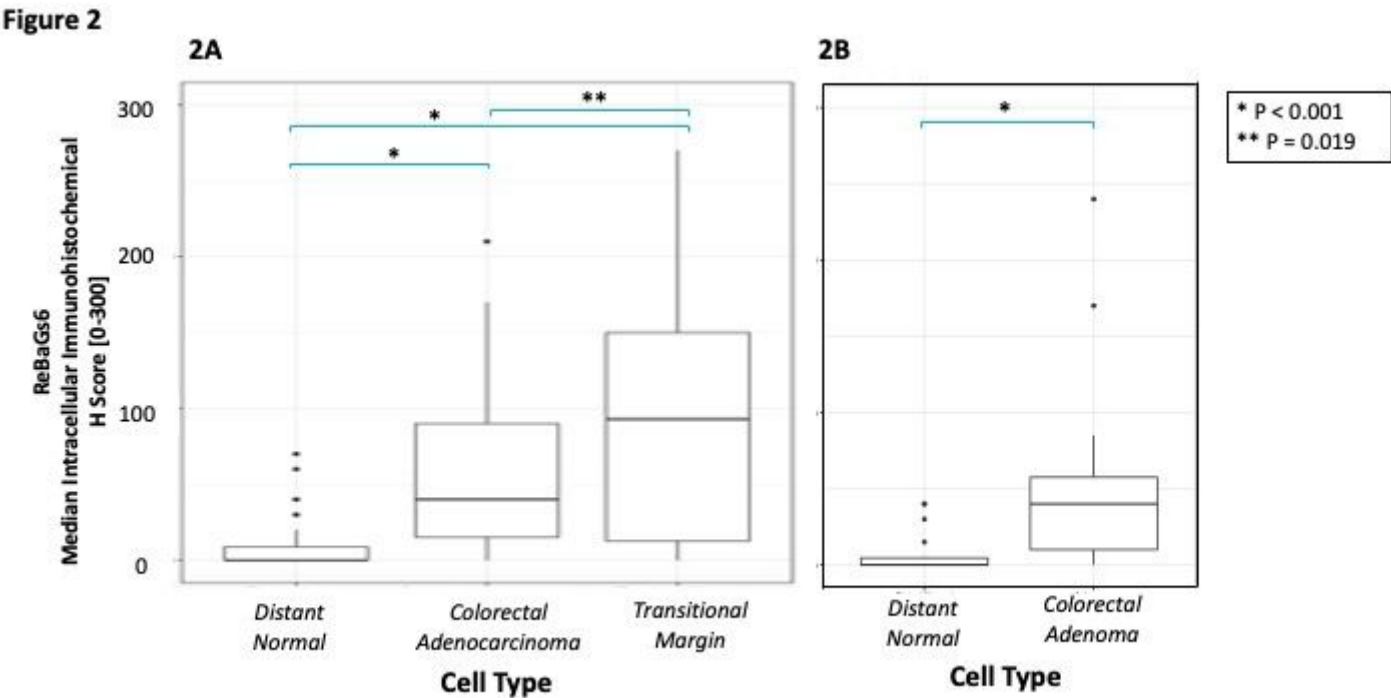

Figure 2

Box plot diagram showing median intracellular immunohistochemical H scores [0-300] in ReBaGs6-stained specimens among patients with CRC, by cell type (A). Box plot diagram showing median intracellular immunohistochemical H scores [0-300] in ReBaGs6-stained specimens among patients with adenoma, by cell type (B).

Figure 3

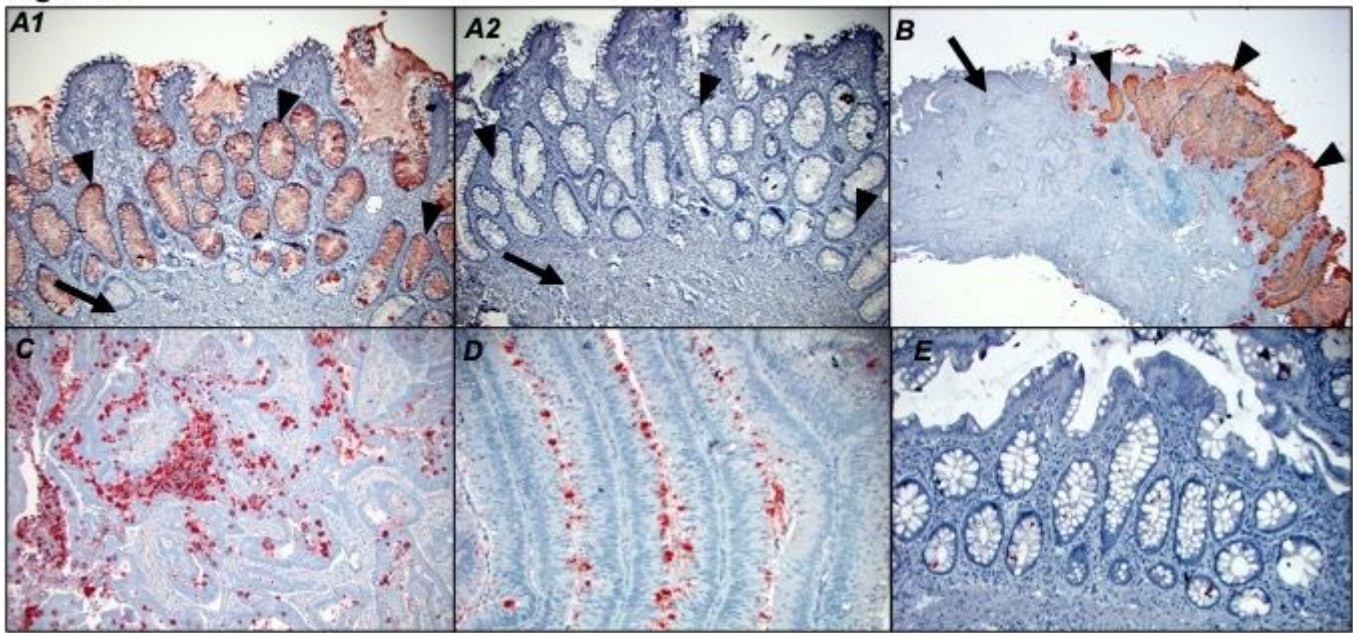

Figure 3

Colon adenocarcinoma (arrows), transitional margin (arrowheads) at 100x magnification treated with ReBaGs6 at 2 µg/mL and haematoxylin (A1) and control isotype mouse IgM and haematoxylin (A2); Colon adenocarcinoma and transitional margin at 40x magnification treated with ReBaGs6 at 2 µg/mL and haematoxylin (B); Colon adenocarcinoma at 100x magnification treated with ReBaGs6 at 2 µg/mL and haematoxylin (C); Colon adenoma at 200x magnification treated with ReBaGs6 at 2 µg/mL and haematoxylin (D); Normal distant colon, 3 cm away from adenocarcinoma (not shown), at 200x magnification, treated with ReBaGs6 at 2 µg/mL and haematoxylin (E).

Figure 4

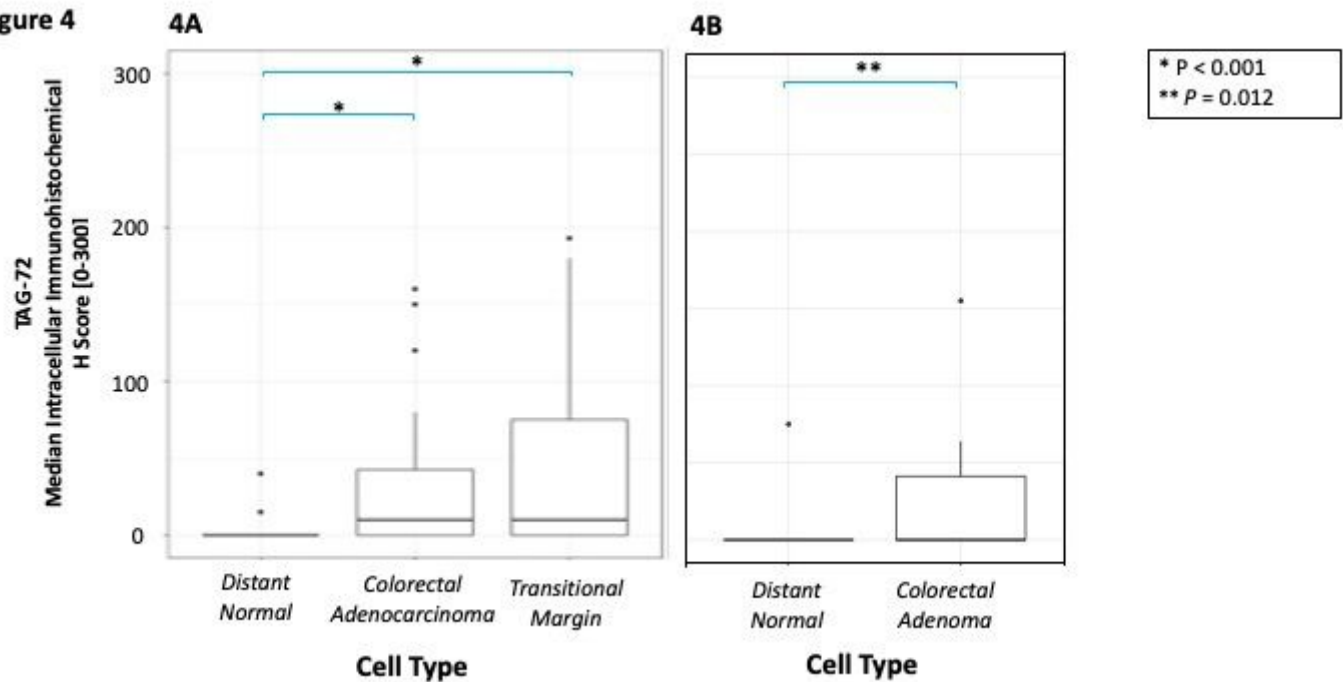

Figure 4

Box plot diagram showing median intracellular immunohistochemical H scores [0-300] in TAG72-stained specimens among patients with CRC, by cell type (A). Box plot diagram showing median intracellular immunohistochemical H scores [0-300] in TAG72-stained specimens among patients with adenoma, by cell type (B).

Figure 5

TAG-72 at 1 µg/mL and haematoxylin –treated: colon adenocarcinoma (arrows) and transitional margin (arrowheads) at 40x magnification (A1); and 100x magnification (A2); colon adenocarcinoma at 100x magnification (B); and normal distant colon, 3 cm away from adenocarcinoma (not shown), at 100x magnification (C).

Figure 6

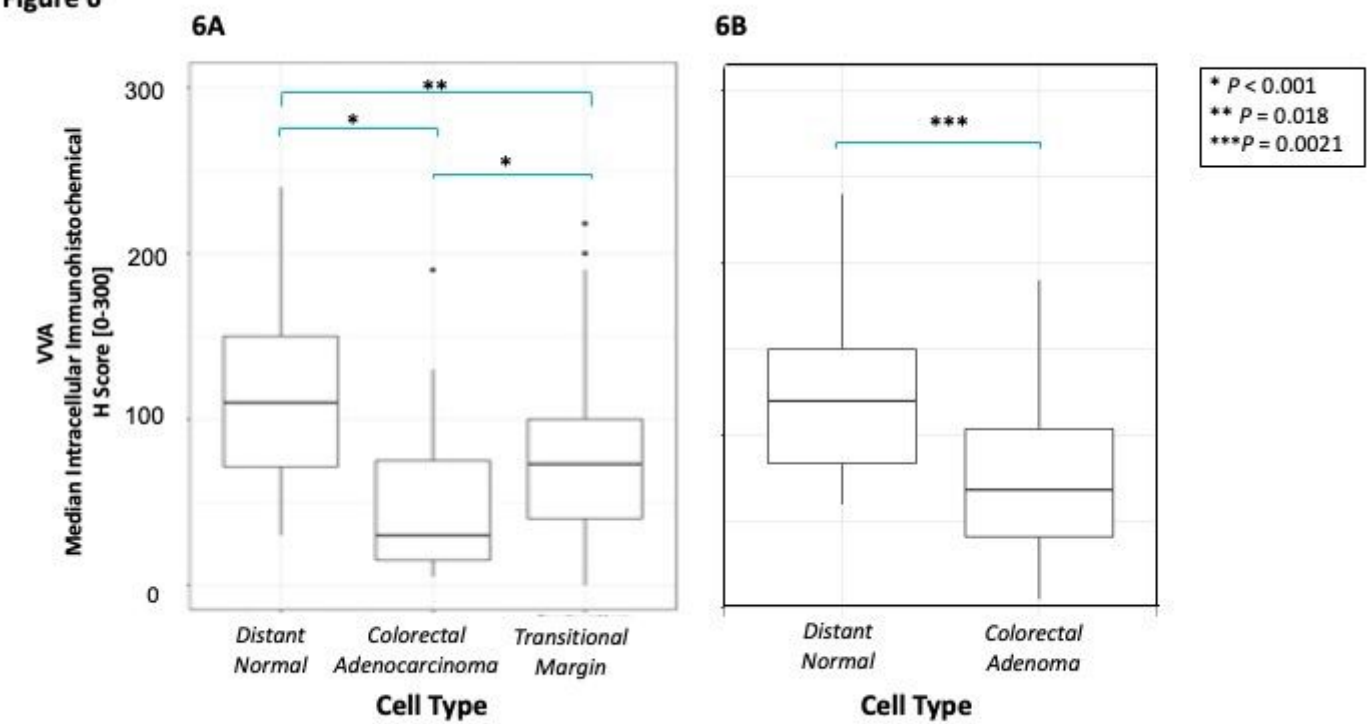

Figure 6

Box plot diagram showing median intracellular immunohistochemical H scores [0-300] in VVA-stained specimens among patients with CRC, by cell type (A). Box plot diagram showing median intracellular immunohistochemical H scores [0-300] in VVA-stained specimens among patients with adenoma, by cell type (B).

Figure 7

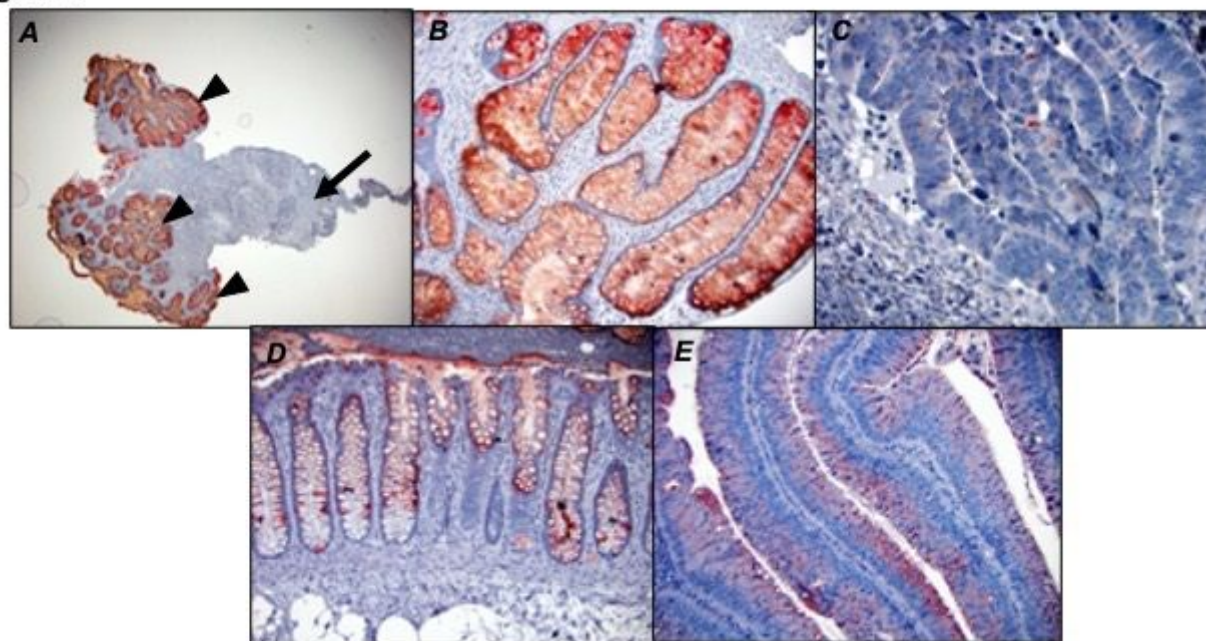

Figure 7

VVA lectin at 2 $\mu\text{g}/\text{mL}$ and haematoxylin – treated: colon adenocarcinoma (arrows) and transitional margin (arrowheads) at 40x magnification (A); transitional margin at 100x magnification (B); colon adenocarcinoma at 200x magnification (C); normal distant colon, 3 cm away from adenocarcinoma (not shown), at 100x magnification (D); colon adenoma at 100x magnification (E).

Supplementary Files

This is a list of supplementary files associated with this preprint. Click to download.

- [SupplementaryTablesRawData.docx](#)