



OPEN ACCESS

EDITED BY

Onur Bender,
Ankara University, Türkiye

REVIEWED BY

Dana Carmen Zaha,
University of Oradea, Romania
Sirajudheen Anwar,
University of Hail, Saudi Arabia

*CORRESPONDENCE

Putri Cahaya Situmorang,
✉ putri.cahaya@usu.ac.id

RECEIVED 30 November 2023

ACCEPTED 19 February 2024

PUBLISHED 27 February 2024

RETRACTED 29 January 2026

CITATION

Situmorang PC, Ilyas S, Syahputra RA, Sari RM, Nugraha AP and Ibrahim A (2024), *Rhodomirtus tomentosa* as a new anticancer molecular strategy in breast histology via Her2, IL33, EGFR, and MUC1.

Front. Pharmacol. 15:1345645.

doi: 10.3389/fphar.2024.1345645

COPYRIGHT

© 2024 Situmorang, Ilyas, Syahputra, Sari, Nugraha and Ibrahim. This is an open-access article distributed under the terms of the [Creative Commons Attribution License \(CC BY\)](https://creativecommons.org/licenses/by/4.0/). The use, distribution or reproduction in other forums is permitted, provided the original author(s) and the copyright owner(s) are credited and that the original publication in this journal is cited, in accordance with accepted academic practice. No use, distribution or reproduction is permitted which does not comply with these terms.

RETRACTED: *Rhodomirtus tomentosa* as a new anticancer molecular strategy in breast histology via Her2, IL33, EGFR, and MUC1

Putri Cahaya Situmorang^{1*}, Syafruddin Ilyas¹,
Rony Abdi Syahputra², Reka Mustika Sari³,
Alexander Patera Nugraha⁴ and Alek Ibrahim⁵

¹Study Program of Biology, Faculty of Mathematics and Natural Sciences, Universitas Sumatera Utara, Medan, Indonesia, ²Department of Pharmacology, Faculty of Pharmacy, Universitas Sumatera Utara, Medan, Indonesia, ³Research Center for Food Technology and Processing, National Research and Innovation Agency (BRIN), Yogyakarta, Indonesia, ⁴Department of Orthodontics, Faculty of Dental Medicine, Universitas Airlangga, Surabaya, Indonesia, ⁵Research Center for Animal Husbandry, National Research and Innovation Agency (BRIN), Bogor, Indonesia

The prevalence of breast cancer among patients in Indonesia is significant. Indonesian individuals maintain the belief that cancer cannot be cured alone by pharmaceuticals and treatment; herbal remedies must be used in conjunction. *Rhodomirtus tomentosa*, also known as Haramonting, is an indigenous Indonesian medicinal plant renowned for its copious antioxidant properties. The objective of study was to assess the impact of haramonting on breast cancer by examining the expression of various biomarker proteins associated with breast cancer. Haramonting was administered to breast cancer model mice at different doses over a period of 30 days. Subsequently, blood and breast samples were obtained for immunohistochemistry and enzyme-linked immunosorbent assays (ELISA). Authors have discovered that there has been a notable rise in the proliferation of epithelial cells in the duct lobes, resulting in the formation of ducts and lobules. Additionally, the researchers discovered that the breasts exhibited distinct clinical and histological alterations. Haramonting possesses the capacity to restore the concentrations of malondialdehyde (MDA) and superoxide dismutase (SOD) to normal levels in the blood serum of rats afflicted with cancer. The histopathological analysis of the breast tissue revealed elevated levels of Her2, IL33, EGFR, and MUC1. The authors also discovered a notable increase in the growth of epithelial cells, with two or more layers of cells reaching towards the centre of the duct. The size of the epithelial cells exhibits variability; however, this state ameliorates with the administration of a dosage of 300 mg/kgBW of this botanical specimen. This study proposes that Haramonting may be effective in treating breast cancer.

KEYWORDS

breast, EGFR, HER2, IL33, MUC1, *Rhodomirtus tomentosa*

1 Introduction

There were a total of 2.3 million cases of breast cancer diagnosed worldwide, resulting in 685,000 deaths in 2020 (Arnold et al., 2022). According to Arnold et al. (2022), a total of 7.8 million women globally were diagnosed with breast cancer throughout the past 5 years. In Indonesia, there were 65,858 reported instances of breast cancer, as stated by Yulastuti et al. (2023) and Gondhowiardjo et al. (2021). The rationale behind the significance of this research lies in the fact that in Indonesia, the treatment of breast cancer, including hormone therapy, surgery, chemotherapy, or radiation therapy, necessitates the inclusion of complementary treatments using natural herbs. The use of herbs has been a longstanding practice since ancient times in Indonesia (Ulaner et al., 2016; Moo et al., 2018). This study serves as a motivation for researchers to develop upcoming herbal medications for breast cancer by utilising indigenous herbal plants from various places in Indonesia. The Novelty of this research lies in the comprehension of molecular protein expression following the ingestion of herbal plants.

Haramonting leaves (*Rhodymyrtus tomentosa*) are antioxidants in traditional medicine (Situmorang et al., 2022). Haramonting exhibits potent antioxidant properties and possesses a compact molecular structure. It has a low level of toxicity (Situmorang et al., 2021a). Consequently, it holds great potential as a pharmaceutical agent in the future, owing to its abundance of secondary metabolite chemicals that can be harnessed for medication development (Situmorang et al., 2021a). The oxidative stress in the body can be lowered by using the antioxidants included in these leaves to bind free radicals (Iriani et al., 2020). The foliage of this herb is often used in an infusion by Indonesians. Haramonting, or *Rhodymyrtus tomentosa*, is a typical North Sumatran herbal plant rich in medicinal compounds. The histology of the liver, kidney, diabetic wound, pulmo damages and cervix cancer have all been shown to improve with the use of this plant (Ilyas et al., 2020; Ilyas and Situmorang, 2021; Rumahorbo et al., 2023; Situmorang et al., 2023; Situmorang et al., 2024). A continuing study has discovered that this plant has inhibited the growth of breast cancer and decreased the expression of MMP9, GLUT-1, and IL-1 β (Rumahorbo et al., 2023). Rhodymyrtone, a chemical found in this plant's leaves, has been shown to stop the spread of A431 cells by lowering the activity and expression of MMP-2. This is achieved by inhibiting the ERK1/2, p38, and FAK/Akt signalling pathways through the activity of NF- κ B (Tayeh et al., 2017).

The proteins Her2, IL33, EGFR, and MUC1 can serve as biomarkers for breast cancer, so this protein was utilised in the course of this investigation. All breast cells produce a protein called human epidermal growth factor receptor type 2 (Her2). In Her2-positive breast tissue, malignancies can grow more quickly (Iqbal, 2014). An additional copy of the gene for the cancers contains the Her2 protein of roughly 20% of breast tumors. Breast cancer cells can increase when Her2 is overexpressed (Gutierrez and Schiff, 2011). A tumor develops when growth becomes unchecked. Her2-positive breast tumors progress more rapidly, metastasize, and recur more than other types (Gutierrez and Schiff, 2011).

Interleukin 33 (IL-33), a cytokine produced by injured epithelial, macrophage, and dendritic cells, is one such substance that can stimulate helper T type 2 (Th2) immunological responses

(Vasanthakumar and Kallies, 2019). Eosinophils, basophils in mast-cell macrophages, and Type 2 innate lymphoid cells which are implicated in allergic inflammation, are activated by IL-33 when it binds to the suppression of tumorigenicity 2 (ST2) (Furukawa et al., 2017). It is released from the nucleus due to damage, stress, or cell death. It has a pro-inflammatory biological effect via the suppression of tumorigenicity 2 (ST2) receptor membrane form, predominantly attached to immune cells (Vasanthakumar and Kallies, 2019). IL-33 serves as a pro-tumorigenic cytokine supporting carcinogenesis and influencing reduced antitumor immunity, as demonstrated by the increased expression of IL33 mRNA and proteins within primary tumors in animal model of breast cancer (Wasmer and Krebs, 2017).

One of the primary targets of a promising new anticancer drug is the epidermal growth factor receptor (EGFR) (Masuda et al., 2012). The EGFR signaling system controls mammalian proliferation, their existence, and maturation of cells (Masuda et al., 2012). Cancers induced by overexpression of EGFR, such as breast cancer, can be treated with EGFR inhibitors because EGFR is present in various hematopoietic cell types (Thomas and Weihua, 2019). It is estimated that over 50% of TNBC and IBC cases display high levels of EGFR (Thomas and Weihua, 2019). Effective limitation of EGFR protein expression helps limit breast cancer development because of the relationship between low mutation and high EGFR levels in breast malignancies (Masuda et al., 2012).

Mucin 1 (MUC1) is a heterodimeric peptide with elevated expression in roughly 90% of TNBC patients (Ren et al., 2004). By interacting with many kinases and effectors associated with transformation, the C-terminal transmembrane component of MUC1 (MUC1-C) is an oncoprotein (Ren et al., 2004). Specifically, in the mitochondria and nucleus of cancer cells, high expression of MUC1-C was found. MUC1's anti-apoptotic function in breast cancer cells generally shields cancer cells from death (Maeda et al., 2018). By interacting with P53 through the P5336 regulatory domain, MUC1 prevents cancer cells from committing suicide. Therefore, MUC1 is a promising biomarker for detecting metastases (Maeda et al., 2018). The objective of this study was to investigate the molecular signaling via Her2, IL33, EGFR, and MUC1 expressions after given *Rhodymyrtus tomentosa* as a botanical treatment for cancer to the breast via organs and the bloods. This work aimed also to elucidate the involvement of *Rhodymyrtus tomentosa* in the molecular signalling pathways of several target proteins, with the ultimate goal of facilitating medication development for cancer treatment.

2 Materials and methods

2.1 Chemical and reagents

The reagents that were utilized for the Enzyme-linked immunosorbent assay (ELISA) technique were 1) Rat Her2 ELISA Kit (orb567086), Biorbyt Ltd., Cambridge, United Kingdom, 2) Rat IL-33 Enzyme-linked immunosorbent assay (ELISA) Kit (ab236714), Abcam, United States, 3) Invitrogen Rat EGFR Enzyme-linked immunosorbent assay (ELISA) Kit (ERA10RB), ThermoFisher Scientific, United States and 4) Rat Mucin-1, Enzyme-linked immunosorbent assay (ELISA)

Kit (MBS7201306) Biorbyt Ltd., Cambridge, United Kingdom. The antibodies used for Immunohistochemistry were Rabbit polyclonal antibody to Her2 (orb223020), Rabbit polyclonal antibody to IL33 (orb536632), Rabbit polyclonal antibody to EGFR isoform a variant (orb308736), Rabbit polyclonal antibody to MUC1 (orb315622) from Biorbyt Ltd., Cambridge, United Kingdom. Furthermore, PBS was used with a buffered solution containing fifty percent glycerol and one percent bovine albumin (BSA) (Cat. No. BS-0812R).

2.2 Preparation of the *Rhodomirtus tomentosa*

Rhodomirtus tomentosa used in this study was collected in its native habitat of Berastagi, North Sumatra Province. The coupon was discovered and accepted by Dr. Etti Sartina Siregar, M.Si, Universitas of Sumatera Utara (USU), and is registered as 044/MEDA/2023 at the Medanense Botanical Herbarium. *Rhodomirtus tomentosa* leaf powder (1.02 kg) was extracted via maceration in technical ethanol to the point of submersion. The extract solvent was changed out every 24 h. After obtaining an ethanol extract, it was evaporated to create a thick ethanol extract. The oil phase, surfactants, and co-surfactants were optimized for this formula. Based on the measured particle size and zeta potential, the SNEDDs formula was selected. *Rhodomirtus tomentosa* leaf extract SNEDDs preparations were then produced using the chosen procedure. The extract was homogenized with Tween 20 and weighed at 0.5 mg. PEG 400 was sonicated, and then capryol 90 was sonicated until a homogenous mixture was achieved.

2.3 Animal handling

Thirty-six females of *Rattus norvegicus* were employed in this study. Rat females are approximately 11–14 weeks old and weigh 180–200 g. There are six female rats in each cage. Female rats were adjusted to the experimental surroundings at 25–3°C and 35%–60% humidity over 2 weeks. Female rats were provided unrestricted water, maize, and pellets and kept under constant lighting conditions for 24 h. The USU FMIPA Medan Medical Research Ethics Committee approved the study (No. 0908/KEPH-FMIPA/2023).

2.4 Research design

This study used a completely randomized design with an experimental research form. After the female rats were acclimatized for 2 weeks, 50 mg/kg BW 7,12-dimethylbenz (α) anthracene (DMBA) was injected subcutaneously into the mammary gland in all groups (except the negative control group or B-). After 3 months, a lump appeared on the rat's breast, and a biopsy was performed to see if the bow was a tumor. When the results of the analysis found that the node was a tumor, the rats were divided into six treatments, namely, group B- were negative controls (standard), B+ were DMBA-induced rats, B1 were DMBA-induced rats +0.2 mg/kg BW vitamin C, B2 were rats induced DMBA + *Rhodomirtus tomentosa* leaves 100 mg/kg BW, and B3 were rats given DMBA + *Rhodomirtus tomentosa* leaves 200 mg/kg BW. Finally, B4 were rats given DMBA + *Rhodomirtus tomentosa* leaves

300 mg/kg BW. *Rhodomirtus tomentosa* was administered orally for 30 days. After 30 days, a ketamine injection was given for dissection, then mammary glands and blood were taken for immunohistochemical analysis and ELISA, respectively.

2.5 Measurement of malondialdehyde (MDA), Neutrophil Gelatinase-Associated Lipocalin (NGAL), and superoxide dismutase (SOD)

MDA: Blood is taken from the heart were placed in the same reagent in 50 mL wells. Each well received 50 mL of biotin-labeled diagnostic ab working solutions. After being covered, the plate was placed in the incubator at 37°C for 45 min. After incubation, wash buffer (350 mL total) was added to each well. A delay of a few minutes was given to the buffer. Each well had the solution drained out and then dried with absorbent paper. After three washing, each well received 100 mL of HRP conjugated working solution. The recovering dish was left to incubate for 30 minutes at 37°C. Substrate reagents totaling 90 mL were added to each well after incubation. Then, after 15 min in an incubator set to 37°C, a fresh cover plate was placed on top of everything. After the last incubation, each well received 50 cc of stop solution, and the vessel was encased to keep the light out. Optical density was measured at 450 nm with an ELISA reader to quantify OD (Ilyas et al., 2020; Simanullang et al., 2022a).

NGAL: Blood is taken from the heart were spun up for 5 minutes at 4,230 rpm. The extra fluid was discarded, and the specimen was split between three 0.5 cc cups. The samples were frozen at –200°C until examination. The readings were taken with a commercially available NGAL. The optical density (OD) was measured using an ELISA reader whose wavelength was 450 nm (Sen et al., 2015).

SOD: After being drawn from the heart for 30 min, blood from the subjects was set aside at room temperature. The materials should be centrifuged for 35 min at 1,600 rpm. Centrifuge the sample, and then transfer the supernatant (200 mL) to an Eppendorf tube. The model and reagents were prepared according to the manufacturer's guidelines. Eppendorf tubes were used to pipette the standard solution into the microplate wells. To serve as controls, rat blood serum and 0.1 mL of buffer were added to the microplate's empty wells. The cover was an identical microplate warmed to 37°C for 90 min. After transferring the contents of the microplate wells to tissue paper to absorb any remaining liquid, the lids were taken out, and each well received 0.1 mL of SOD antibody. The plate was closed and treated at 37°C for an hour. After treatment, add 0.1 mL of secondary antibody to each plate. For 30 min at 37°C, keep the microplate covered and in the incubator. Each well was flooded with TMB after five wash buffer rinses. Microplates must be coated and incubated at 38°C for 35 min to turn blue. The specimen's level was identified by measuring the optical density at 450 nm using an ELISA after adding as low as 0.1 mL of tetramethyl benzidine (TMB) stop solution (Simanullang et al., 2022a).

2.6 Enzyme-linked immunosorbent assay (ELISA)

To prevent clotting, the blood is collected in a tube containing an anticoagulant such as EDTA or citrate. The vials were incubated at

ambient temperature for a duration of 10–20 min prior to being centrifuged at a speed of 2000–3,000 revolutions per minute for 20 min. Subsequently, ten-well microplates were employed to create the standards. Dispense 100 μ l of normal diluent into well 1 and 50 μ l into well 2. Wells 3 and 4 each hold 50 μ l of liquid, which is taken from the combined liquid in wells 1 and 2. Similarly, wells 5 and 6 augment the solution volume by an extra 50 μ l compared to the previous well, and this pattern continues until wells 9 and 10, which add another 50 μ l to the volume of the preceding wells. Subsequently, the mixture is incubated for a duration of 30 min at a temperature of 37°C, continuing throughout the night. Making the washing solution involved dissolving 1 mL in 29 mL of distilled water. Subsequently, once the well has been depleted, proceed to cleanse it thoroughly by doing five washes with the cleaning solution prepared in Step 3. The antigen in the sample is made to adhere to the plate by adding a blocking buffer container plate should be incubated for 60 min at 37°C or 40°C for 24 hours. Each well was filled with a ratio of 10 μ l of sample and 40 μ l of diluent. Drop the piece directly into the bottom of the well. The next step is to thoroughly combine the sample and sample diluent. Keep the plate in a warm incubator for 120 min. To each well, add 100 μ M biotinylated antibody. For 24 h, it should be incubated at 37°C for 60 min. The contents of the well should then be drained, and the washing solution made in Step 3 should be used to clean the well five times. Into each well, pour 100 μ l of ABC solution. Store at 37°C for 30 min. After that, empty the well and scrub with the washing solution made in Step 3 five times. Each well was then treated with 90 μ l of HRP conjugate and 90 μ l of TMB. For 30 min, leave the plate at 37°C. We injected 100 μ l of stop solution into each well to cause a blue-to-yellow colour change. Optical density (OD) results should be determined using an ELISA reader at 450 nm (Simanullang et al., 2022a).

2.7 Immunohistochemistry

The breast tissue was immersed in Xylol I and II for a duration of 10 min, after which the specimen was immersed in absolute alcohol I, II, III, 95% alcohol, 80% alcohol, and 70% alcohol successively for 5 min each. For each immersion, there were two rinses after this. Immerse each item in deionized water for a duration of 2 min. The preparations were soaked in a solution containing citric acid at a concentration of 0.01 M and a pH of 6.0. To prevent the tissue from becoming dry, it was advisable to microwave it for 10 min until it reached a boiling point. Immerse the container in the solution and subsequently allow it to reach ambient temperature. After the drug has cooled down, extract it and cleanse it with PBS (pH 7.4) for a duration of 3 minutes, repeated three times. A 3% solution of hydrogen peroxide (H₂O₂) was carefully applied onto a glass slide to inhibit peroxidase activity within the cells. Three consecutive flushes with PBS lasting 3 minutes each were followed by 15 min of immersion in a 30% H₂O₂ solution at room temperature. Block at 37°C for half an hour after washing the absorbent paper with PBS and adding 5% normal serum (with secondary antibodies of the same or similar species). Using porous paper, drain any additional water from the space around the tissue before adding the primary antibody dilution. If there is no

negative control for PBS, enter it here. Slides were stored in a moist container overnight at 4°C after incubation with diluted primary antibodies (Her2, IL33, EGFR, and MUC1). The correct antibody dilution was determined after optimisation of the previous dilution. After three 2-min washes in PBS, the slides were dried on absorbent paper before being re-incubated for 30 minutes at 37°C with HRP-conjugated secondary antibodies. Tissue sections were examined under a microscope after being washed for 3 minutes, repeated four times, dried with absorbent paper, and then infiltrated with DAB substrate. Brown or fawn hues provide a good clue. Careful monitoring is necessary to prevent the colour from becoming too intense. If a reaction occurs, stop it by pouring water over the mixture. Hematoxylin staining is carried out by soaking the specimen briefly in Harris hematoxylin solution (for about half a minute), rinsing it with water, then dipping it in a 1% alcohol + HCL solution, and then washing again with water (optional). Dip into a solution of 70%, 80%, 90%, 95%, absolute alcohol I and II, and xylol I and II, then wash with water. Then it was dried in a fume cupboard for 2 minutes in each solution. A microscope is used to examine the slide, which is protected by a cover slip (Situmorang et al., 2021b; Simanullang et al., 2022b).

2.8 Statistical analysis of data

The test phase entails establishing a hypothesis, computing test statistics, making decisions, and drawing conclusions before the data is shown with the mean and standard deviation and analyzed using ANOVA with Duncan's advanced test. The Kruskal–Wallis test was used to see if there is a difference of statistical significance among the groups specified by the variable that is independent and dependent.

3 Results

3.1 Analysis of malondialdehyde (MDA), Neutrophil Gelatinase-Associated Lipocalin (NGAL), and superoxide dismutase (SOD) levels

Analysis of 7,12-dimethylbenz (α) anthracene (DMBA)-induced rat blood serum is depicted in Figure 1. There was a highly significant ($p = 0.030$) between the two groups and it shown in Figure 1A, regarding SOD levels. The B+ group also differed significantly from the vitamin C (B0) group and the B3 (300 mg/KgBW) group ($p = 0.045$; 0.040). The correlation between B1 and B2 was not statistically significant ($p > 0.05$). Figure 1B displays a statistically significant ($p = 0.020$) difference in MDA levels between the negative and positive controls. The B+ group also differed significantly from the vitamin C (B0) group and the B3 (300 mg/KgBW) group ($p = 0.035$; 0.040). Groups B1 and B2 did not differ significantly from group B+ ($p > 0.05$). Figure 1C shows that the control group's NGAL levels are significantly more than the positive control group ($p = 0.002$). The B+ group also differed inconsiderably from the vitamin C (B0) group and the *Rhodomyrtus tomentosa* or B3 (300 mg/KgBW) group ($p = 0.005$; 0.03). Groups B1 and B2 did not differ significantly from group B+ ($p > 0.05$).

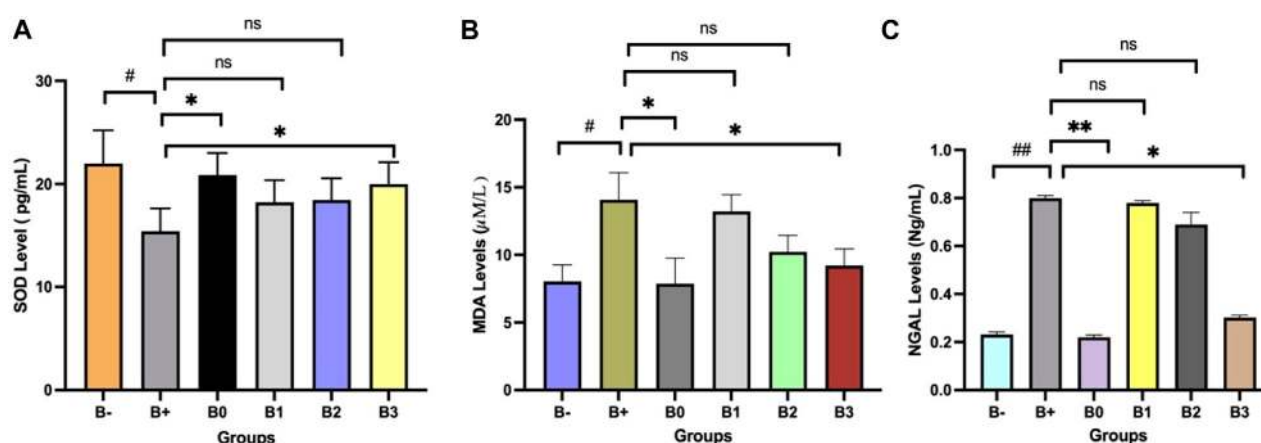

FIGURE 1

Effect of Haramonting (*Rhodymyrtus tomentosa*) on SOD, MDA and NGAL levels. (A) SOD Level, (B) MDA levels, (C) NGAL levels. B-: Untreated groups, B+: rats induced by DMBA, B0: rats induced by DMBA + Vitamin c, B1: rats induced by DMBA + 100 mg/kgBW Haramonting, B2: rats induced by DMBA + 200 mg/kgBW Haramonting, B3: rats induced by DMBA + 300 mg/kgBW Haramonting (nsp > 0.05, #p < 0.05 vs. B-, ##p < 0.01 vs. B-, *p < 0.05 vs. B+, **p < 0.01 vs. B+).

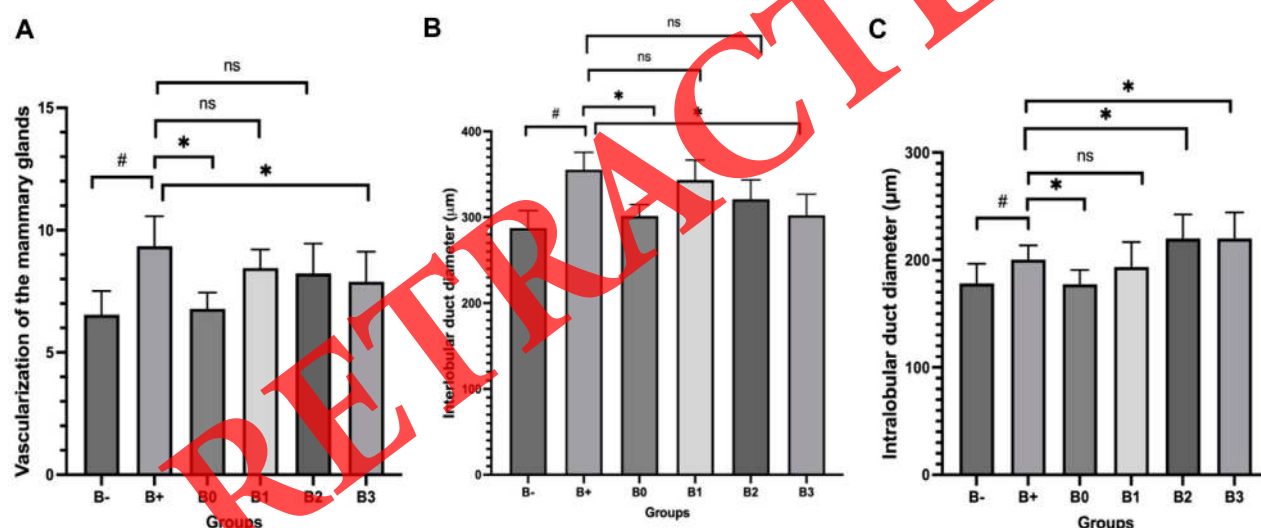

FIGURE 2

Histological analysis of DMBA-induced breast tissue and after Haramonting (*Rhodymyrtus tomentosa*) administration. (A) Vascularization of the mammary glands, (B) Interlobular duct diameter, (C) Intralobular duct diameter. B-: Untreated groups, B+: rats induced by DMBA, B0: rats induced by DMBA + Vitamin c, B1: rats induced by DMBA + 100 mg/kgBW Haramonting, B2: rats induced by DMBA + 200 mg/kgBW Haramonting, B3: rats induced by DMBA + 300 mg/kgBW Haramonting (nsp > 0.05, #p < 0.05 vs. B-, ##p < 0.01 vs. B-, *p < 0.05 vs. B+).

3.2 Analysis of histological appearance of breast tissue after 7,12-Dimethylbenz[a]anthracene (DMBA) induction

The histology of Hematoxylin-eosin-stained breast tissue is shown in Figure 2. There was a highly significant ($p = 0.020$) between the two groups depicted in Figure 2A, which examines mammary gland vascularization. The B+ group also differed significantly from the vitamin C (B0) group and the B3 (300 mg/KgBW) group ($p = 0.040$; 0.030). The correlation between B1 and B2 was insignificant ($p > 0.05$). Figure 2B displays a statistically significant ($p = 0.040$) difference in interlobular duct diameter between the C- group (no treatment) and the

positive control group (treatment). The B+ group also differed significantly from the vitamin C (B0) group and the B3 (300 mg/KgBW) group ($p = 0.030$; 0.040). Groups B1 and B2 did not differ significantly from group B+ ($p > 0.05$). Figure 2C displays a statistically significant ($p = 0.045$) difference in intralobular duct diameter between the C- group (no treatment) and the treatment group. The 200 mg/kgBW and 300 mg/KgBW *Rhodymyrtus tomentosa* groups showed significantly different results from the vitamin C (B0) group ($p = 0.030$; 0.040; 0.040). The B1 and B+ groups did not differ significantly ($p > 0.05$). Group B+ mammary glands showed histopathological evidence of the development of aberrant cells and ducts. In addition, some alterations offer many cells undergoing aberrant

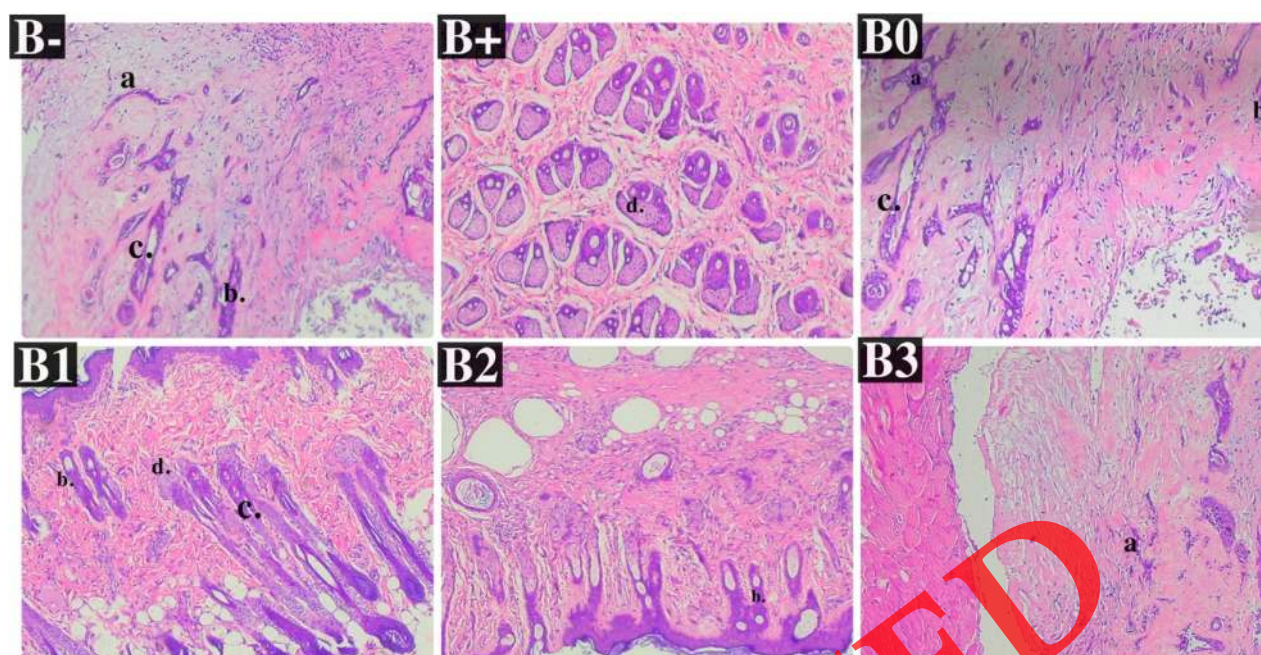

FIGURE 3
Effect of Haramonting (*Rhodomyrtus tomentosa*) on histology of DMBA-induced breast tissue. B-: Untreated groups, B+: rats induced by DMBA, B0: rats induced by DMBA + Vitamin C, B1: rats induced by DMBA + 100 mg/kgBW Haramonting, B2: rats induced by DMBA + 200 mg/kgBW Haramonting, B3: rats induced by DMBA + 300 mg/kgBW Haramonting. The letter description: (A) Duct, (B) Intralobular ducts, (C) Interlobular ducts, (D) Acinus (x400).

mitosis and two or more layers of epithelium extending into the ductal lumen, with epithelium of varying sizes. As shown in Figure 3, ductal carcinoma in the mammary gland ducts has migrated to the stroma, and there is ductal carcinoma *in situ* (CIS) in one vent.

3.3 Analysis of Her2 expression in serum and histology of breast tissue after 7,12-Dimethylbenz[a]anthracene (DMBA) induction

Her2 levels were measured in the serum of induced rats and found to be highest in the group that received the most minimal DMBA dosage; 100 mg/kg BW. Her2 scores were discovered to be the lowest in the B-, followed by B0 ($p = 0.002$) and B3 ($p = 0.004$). No significant variations were comparing B+ and B1 ($p > 0.05$), in contrary between B2 and B3 (Figure 4A). Comparison of breast tissue histology between B+, B-, and B0 groups revealed statistically significant differences. Results from administering 100 mg/kgBW or 200 mg/kgBW are statistically indistinguishable. As can be observed in Figure 5 and Table 1, the number of blood vessels generated in these tumors of the rat mammary gland increases proportionally with tumor size.

3.4 Analysis of IL-33 expression in serum and histology of breast tissue after 7,12-Dimethylbenz[a]anthracene (DMBA) induction

Analysis of DMBA-induced rat serum indicated that IL-33 was most abundant in rats given 100 and 200 mg/kg BW of DMBA. The

untreated group (B-) had the lowest IL-33 levels, followed by the B0 (Vitamin C) group and then the B3 (300 mg/kg BW) group ($p = 0.040$; 0.040; 0.030). Figure 4B shows significant variations between B+ and B- and between B0 and B3, but no significant variations were compared between B1, B2, and B+ ($p > 0.05$). Statistical analysis of breast tissue histology regarding IL-33 expression revealed a significant difference between the B+ and B- and B0 groups. The results of administering high concentrations, namely, 200 and 300 mg/kg BW, are comparable or not statistically significant (Figure 6; Table 2). IL-33 expression was most influential in group B+ and lowest in groups B- and B3, as determined by ELISA analysis of blood serum.

3.5 Analysis of EGFR expression in serum and histology of breast tissue after 7,12-Dimethylbenz[a]anthracene (DMBA) induction

Serum EGFR levels in the 100 mg/kgBW and 200 mg/kgBW DMBA-induced rat groups were compared with those in the DMBA-induced rats group. EGFR levels were observed to be lowest in the untreated (B-) group, the B0 (Vitamin C) group, and the B3 (300 mg/kg BW) group, respectively ($p = 0.002$, 0.002, and 0.040). Figure 4C shows statistically significant differences between the B+ and B-, B0, and B3 groups but not between the B1 and B2 groups and the B+ group ($p > 0.05$). Post-hoc tests on breast tissue histology for EGFR expression showed significant differences between the B+ and B- and B0-positive groups. 100 and 200 mg/kg BW were not significantly different from B+ (Figure 7; Table 3). The maximum levels of EGFR expression were

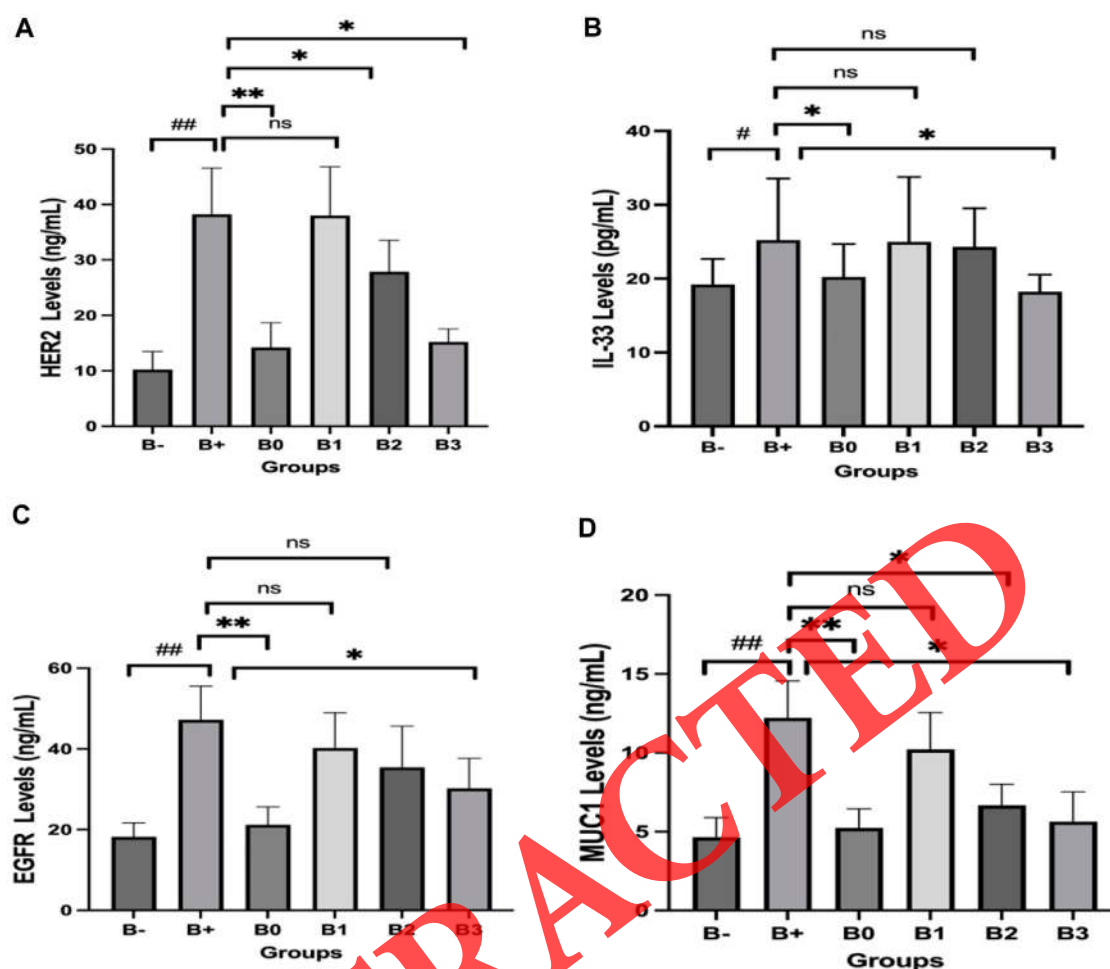

FIGURE 4

Effect of Haramonting (*Rhodomyrtus tomentosa*) on several cancer biomarkers in blood serum of DMBA-induced rats. (A) Her2, (B) IL-33, (C) EGFR, (D) MUC1. B-: Untreated groups, B+: rats induced by DMBA, B0: rats induced by DMBA + Vitamin C, B1: rats induced by DMBA + 100 mg/kgBW Haramonting, B2: rats induced by DMBA + 200 mg/kgBW Haramonting, B3: rats induced by DMBA + 300 mg/kgBW Haramonting. (ns >0.05 , # $p < 0.05$ vs. B-, ## $p < 0.01$ vs. B-, * $p < 0.05$ vs. B+, ** $p < 0.01$ vs. B+).

found in groups B+, B1, and B2, while the lowest levels were found in group B-, followed by B3 (the highest dose).

3.6 Analysis of MUC1 expression in serum and histology of breast tissue after 7,12-Dimethylbenz[a]anthracene (DMBA) induction

Serum MUC1 levels were highest in the DMBA-induced rat group, followed by the 100 mg/kg BW dosage group, in an analysis of rats exposed to the chemical. With respective p -values of 0.002, 0.002, 0.030, and 0.030, the untreated group (B-) had the lowest MUC1 levels, followed by group B0 (Vitamin C), group B2, and group B3. No significant variations in the B1 and B+ ($p > 0.05$; Figure 4D). Breast tissue histology for MUC1 expression was compared using a Kruskal–Wallis analysis and a Mann–Whitney test, both of which revealed a significant difference between the B+ and B- and B0 groups (not substantial B- vs. B0). Compared to B+ (Figure 8; Table 4), the haramonting dosage was insignificant when

administered at any dose. Groups B+, B1, B2, and B3, showed the highest EGFR expression, whereas groups B- and B0 (as a control) showed the lowest.

4 Discussion

Dimethylbenz[a]anthracene (DMBA) raised Malondialdehyde (MDA) and Neutrophil Gelatinase-Associated Lipocalin (NGAL) levels and lowered SOD levels in rats (Figure 1). Due to their abnormal metabolism, cancer cells produce excess reactive oxygen species (ROS), necessitating a robust and active antioxidant system to protect healthy cells from death (Liou and Storz, 2010). The body produces the enzyme superoxide dismutase (SOD) to neutralize harmful superoxide free radicals-the production of which is characterized by excessive MDA resulting from an increase in free radicals (Nita and Grzybowski, 2016). The quantity of malondialdehyde in the blood of cancer patients is widely used as an indicator of oxidative stress and antioxidant status. Multiple forms of cancer have been linked to neutrophil

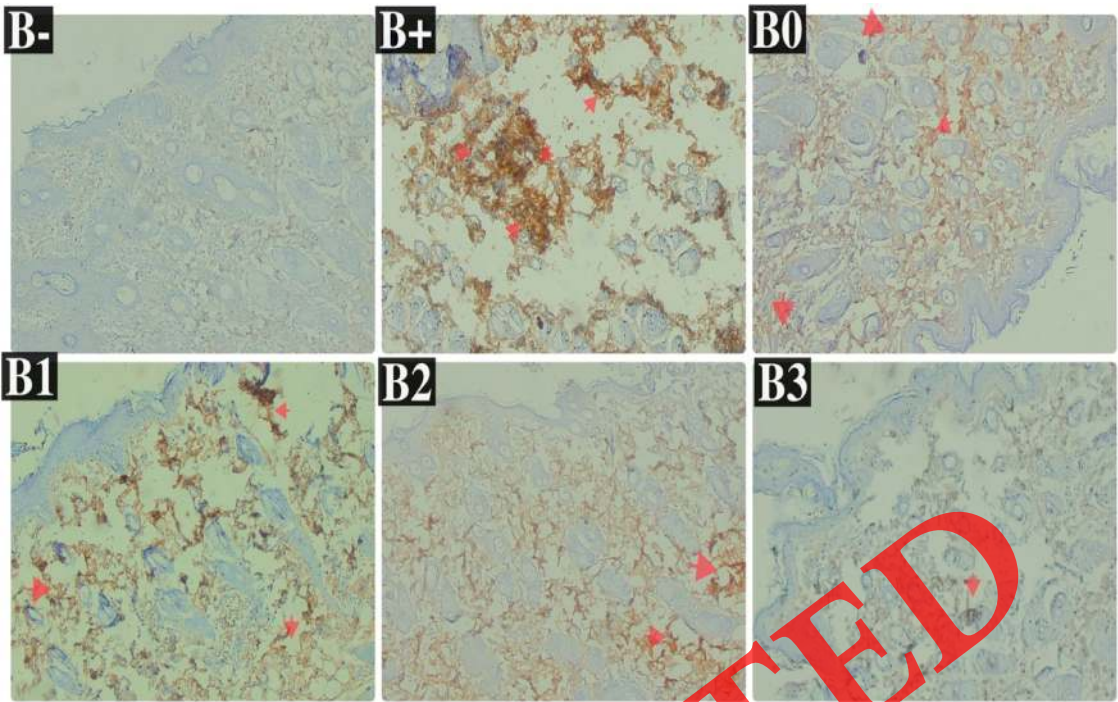

FIGURE 5
Expression of Her2 on breast histological changes after administration of *Rhodomirtus tomentosa* in DMBA-induced rats. B-: Untreated groups, B+: rats induced by DMBA, B0: rats induced by DMBA + Vitamin c, B1: rats induced by DMBA + 100 mg/kgBW Haramonting, B2: rats induced by DMBA + 200 mg/kgBW Haramonting, B3: rats induced by DMBA + 300 mg/kgBW Haramonting.

TABLE 1 The Her2 expression in breast tissue after administration of Haramonting (*Rhodomirtus tomentosa*).

Groups	Mean ± SD	The comparison between two groups (p-value by Mann- whitney test)						
		Groups	B-	B+	B0	B1	B2	B3
B-	7.11 ± 1.11	B-		0.0010	0.200	0.0010	0.0010	0.200
B+	23.05 ± 5.15	B+			0.010	0.200	0.050	0.010
B0	11.21 ± 3.14	B0				0.020	0.020	0.200
B1	20.12 ± 5.05	B1					0.200	0.020
B2	18.23 ± 5.21	B2						0.020
B3	10.14 ± 2.18	B3						

Note: B-: untreated groups, B+: rats induced by DMBA, B0: rats induced by DMBA + Vitamin c, B1: rats induced by DMBA +100 mg/kgBW, haramonting, B2: rats induced by DMBA +200 mg/kgBW, haramonting, B33: rats induced by DMBA +300 mg/kgBW, haramonting.

gelatinase-associated lipocalin (NGAL) (Sen et al., 2015). The NGAL complex may be involved in its oncogenic effects. The transcript and protein levels of NGAL are studied in a diverse spectrum of malignancies (Candido et al., 2014). NGAL levels were consistently higher in solid tumours compared to relatively normal tissue (Candido et al., 2014). NGAL expression is lower in all metastatic tumours compared to primary tumours (Sen et al., 2015). Antioxidants in plants, such as *Rhodomirtus tomentosa*, are needed to maintain a healthy balance, reduce oxidative stress, and improve immunological function. Antioxidants are effective against autooxidation by interfering with the spread of free radicals (Vo and Ngo, 2019). Rhodomirtone’s active ingredients consist of

rhodomirtial A and B, contributing to reducing MMP-2/9 activity, thereby preventing cell metastasis and acting as an anticancer (Wunnoo et al., 2021; Simanullang et al., 2022a). Breasts undergo different clinical and histopathological changes because hormone levels fluctuate according to the phase of the estrous cycle. Oestrogen and progesterone are mitogens of the mammary epithelium and induce the proliferation of the intralobular duct epithelium as well as the development of ducts and lobules (Arendt and Kuperwasser, 2015). The authors concur that this research employs the proteins Her2, EGFR, MUC1, and IL-33. HER2 is a constituent of the human epidermal growth factor receptor (EGFR) family (Gutierrez and Schiff, 2011). It

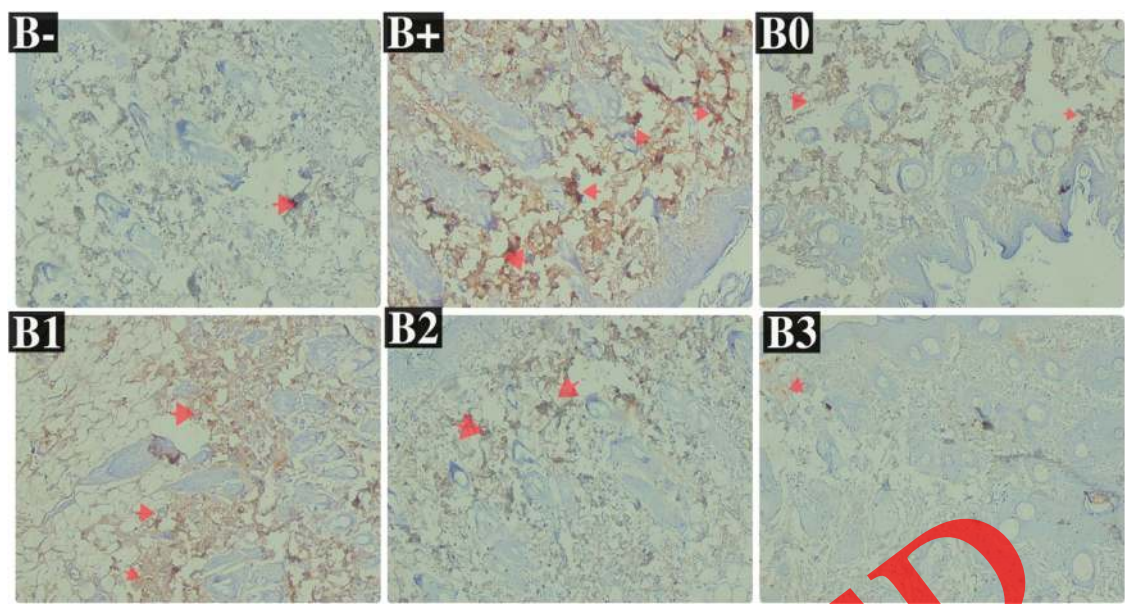

FIGURE 6
Expression of IL-33 on breast histological changes after administration of *Rhodomyrtus tomentosa* in DMBA-induced rats. B-: Untreated groups, B+: rats induced by DMBA, B0: rats induced by DMBA + Vitamin c, B1: rats induced by DMBA + 100 mg/kgBW Haramonting, B2: rats induced by DMBA + 200 mg/kgBW Haramonting, B3: rats induced by DMBA + 300 mg/kgBW Haramonting.

TABLE 2 The IL-33 expression in breast tissue after administration of Haramonting (*Rhodomyrtus tomentosa*).

Groups	Mean ± SD	The comparison between two groups (p-value by Mann- whitney test)						
		Groups	B-	B+	B0	B1	B2	B3
B-	11.43 ± 2.80	B-		0.040	0.060	0.040	0.060	0.060
B+	20.15 ± 3.44	B+			0.040	0.060	0.040	0.040
B0	13.09 ± 5.14	B0				0.040	0.060	0.060
B1	19.20 ± 4.25	B1					0.040	0.040
B2	12.53 ± 5.19	B2						0.060
B3	11.09 ± 3.21	B3						

Note: B-: untreated groups, B+: rats induced by DMBA, B0: rats induced by DMBA + Vitamin c, B1: rats induced by DMBA +100 mg/kgBW, haramonting, B2: rats induced by DMBA +200 mg/kgBW, haramonting, B33: rats induced by DMBA +300 mg/kgBW, haramonting.

triggers the activation of signalling pathways that stimulate cell proliferation and survival by forming pairs with other members of the EGFR family (Zakaria et al., 2019). The overexpression of MUC1 in breast cancer is a result of elevated gene dosage and transcription levels, along with the absence of post-transcriptional regulation (Jing et al., 2019). IL-33 exhibits a dual function as both a cytokine that promotes tumour growth and a cytokine that inhibits tumour growth (Zhang et al., 2022). Her2 expression is elevated in both serum and breast tissue after DMBA induction (Gutierrez and Schiff, 2011). Vitamin C has demonstrated potential in randomised, controlled clinical studies. High-dose Vitamin C treatment has the potential to become an effective strategy in cancer management, which is why it is employed as a comparator (Mussa et al., 2022). Overexpression of HER2 receptors in breast tissue can cause abnormal cell proliferation. Tumors overproduce Her in roughly 15%–20% of breast cancer survivors, and this excess HER2 in tumor cells promotes cancer progression

(Krishnamurti and Silverman, 2014). Tumors that overproduce Her2 (HER2-positive) tend to develop more rapidly and to metastasis (spread to other parts of the body) than tumors that do not (Gutierrez and Schiff, 2011). Haramonting’s antioxidants reduce Her2 expression by neutralising free radicals and preventing their harmful effects. This promotes the presence of a greater number of healthy cells that are resistant to cancer throughout By giving oxaliplatin to SW480/Res cells, the IC50 value goes down by a lot, and this is true whether Her2 inhibition is used alone or with other treatments (Ding et al., 2014). When Her2 inhibitors were added to the LS174T cell line, they worked better together, but only when oxaliplatin was used at a concentration of 20 M or higher (Pirpour Tazehkand et al., 2018). *Rhodomyrtus tomentosa* contains several acylphloroglucinols, including rhodomyrtoson A-D, rhodomyrtone, and several additional polyphenol compounds such as combretol, and methylellagic acid. *Rhodomyrtus tomentosa* leaves have a lot of antioxidant power

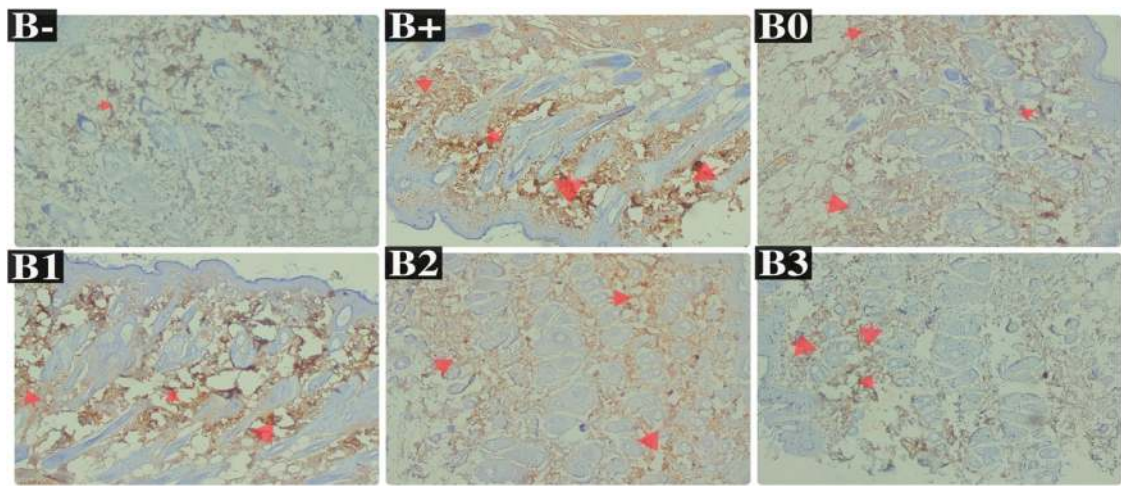

FIGURE 7
Expression of EGFR on breast histological changes after administration of *Rhodomyrtus tomentosa* in DMBA-induced rats. B-: Untreated groups, B+: rats induced by DMBA, B0: rats induced by DMBA + Vitamin c, B1: rats induced by DMBA + 100 mg/kgBW Haramonting, B2: rats induced by DMBA + 200 mg/kgBW Haramonting, B3: rats induced by DMBA + 300 mg/kgBW Haramonting.

TABLE 3 The EGFR expression in breast tissue after administration of Haramonting (*Rhodomyrtus tomentosa*).

Groups	Mean ± SD	The comparison between two groups (p-value by Mann- whitney test)						
		Groups	B-	B+	B0	B1	B2	B3
B-	6.18 ± 1.09	B-		0.0010	0.060	0.0010	0.0010	0.060
B+	25.15 ± 6.20	B+			0.030	0.100	0.060	0.100
B0	11.29 ± 2.16	B0				0.040	0.040	0.040
B1	23.89 ± 3.45	B1					0.060	0.040
B2	20.43 ± 5.26	B2						0.040
B3	10.59 ± 2.81	B3						

Note: B-: untreated groups, B+: rats induced by DMBA, B0: rats induced by DMBA + Vitamin c, B1: rats induced by DMBA +100 mg/kgBW, haramonting, B2: rats induced by DMBA +200 mg/kgBW, haramonting, B33: rats induced by DMBA +300 mg/kgBW, haramonting.

because they contain phytochemicals like α -tocopherol and 9-hydroxy-4,7-megastigdien-3-one (Pirpour Tazehkand et al., 2018; Situmorang et al., 2021a).

DMBA induces increased serum and breast tissue IL-33 expression. By enlisting a subset of immune cells that can modify and enforce tumor shrinkage, IL-33 is showing promise as a potent modulator (Zhang et al., 2022). When the immune system detects tissue injury, stress, or infection, it releases IL-33, a cytokine that originates in the epithelium (Gao et al., 2015). In a malignant immune system, IL-33 can promote or inhibit tumor growth (Gao et al., 2015). The latest study has revealed that IL-33 can, directly and indirectly, promote antitumor activity by stimulating immunological effector cells such as TNK, CD8⁺, and white blood cell members (Bailly and Vergoten, 2021). Tissue-specific environmental variables may control the equilibrium of IL-33-induced immunological reactions, while the relevance of IL-33 in cancer immunity remains debatable (Zhang et al., 2022). During viral infection, IL-33 expression increases, and oxidative stress in breast tissue is involved in IL-33 expression in epithelial cells via the MAPK signaling pathway (Bailly and Vergoten, 2021). Acylphloroglucinols

can be found in haramonting. PMT7, a chemotherapeutic substance, was discovered to eradicate malignants by blocking phagocytosis. In contrast, the acyl phloroglucinol derivative can trigger the production of autophagosomes in follicular cells, which is an exciting connection (Broadley et al., 2011).

Increased EGFR expression is observed in both blood and breast tissue after induction with DMBA. Overexpression of EGFR has been observed in that it is found that more than 78% of cases of triple-negative breast carcinoma (TNBC), thus providing a possible clinical approach. In breast cancer, response rates to anti-EGFR medicines have been dismal in clinical studies (Zakaria et al., 2019). Therefore, the signaling mechanism leading to the development of breast cancer cannot be effectively blocked by currently available EGFR inhibitors (Thomas and Weihua, 2019). Effective limitation of EGFR protein expression helps limit breast cancer development because of the link between weak mutagenesis and increased EGFR expression in breast carcinoma (Thomas and Weihua, 2019). Antioxidants, such as the flavonoids found in haramonting, and antioxidant enzymes like SOD, CAT, GPX, and TRX, can restore blood levels that have been thrown off

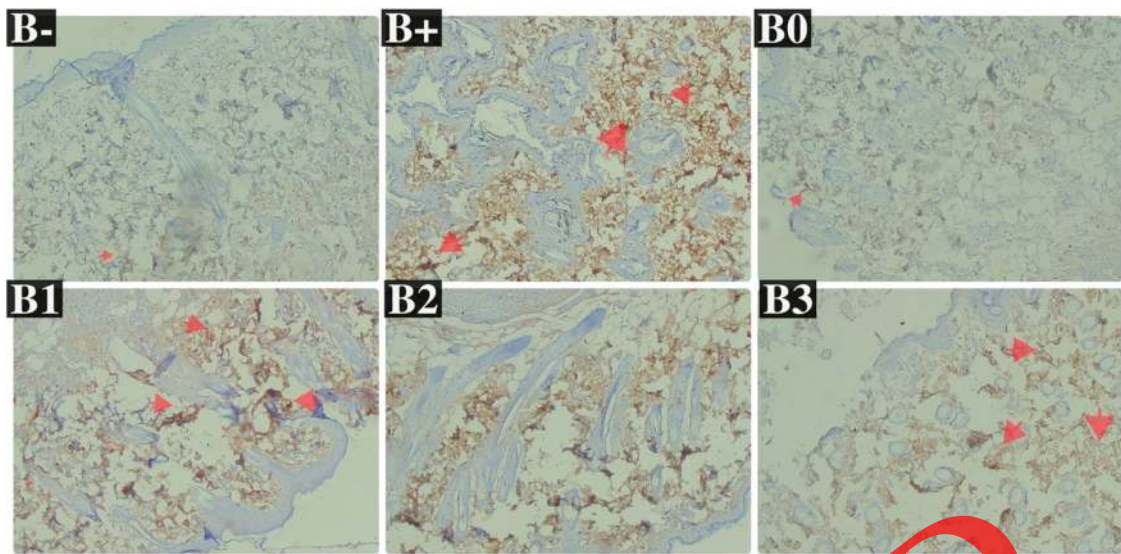

FIGURE 8
Expression of MUC1 on breast histological changes after administration of *Rhodomirtus tomentosa* in DMBA-induced rats. B-: Untreated groups, B+: rats induced by DMBA, B0: rats induced by DMBA + Vitamin c, B1: rats induced by DMBA + 100 mg/kgBW Haramonting, B2: rats induced by DMBA + 200 mg/kgBW Haramonting, B3: rats induced by DMBA + 300 mg/kgBW Haramonting.

TABLE 4 The MUC1 expression in breast tissue after administration of Haramonting (*Rhodomirtus tomentosa*).

Groups	Mean ± SD	The comparison between two groups (p-value by Mann- whitney test)						
		Groups	B-	B+	B0	B1	B2	B3
B-	7.88 ± 1.95	B-		0.0010	0.060	0.0010	0.0010	0.0010
B+	25.97 ± 5.13	B+			0.0010	0.100	0.100	0.100
B0	8.19 ± 1.06	B0				0.0010	0.0010	0.0010
B1	25.13 ± 5.16	B1					0.100	0.100
B2	24.01 ± 4.05	B2						0.100
B3	20.20 ± 4.18	B3						

Note: B-: untreated groups, B+: rats induced by DMBA, B0: rats induced by DMBA + Vitamin c, B1: rats induced by DMBA +100 mg/kgBW, haramonting, B2: rats induced by DMBA +200 mg/kgBW, haramonting, B3: rats induced by DMBA +300 mg/kgBW, haramonting.

by the increased burden of ROS caused by DMBA (Gusti et al.,2021) as the cancer prevention and treatment relating to antioxidant systems. An intriguing study in this area found that *Rhodomirtus tomentosa* produces glutathione, suggesting that blocking the glutathione and TRX signaling pathways can cause cancer cells to self-destruct and reduce their expression of the EGFR (Lin et al., 2020).

After DMBA induction, MUC1 protein expression rose in serum and breast tissue. Unlike typical duct epithelial cells, MUC1 is highly expressed in breast carcinoma. According to the available evidence, MUC1 promoter methylation status is linked to MUC1 overexpression, which is related to a poor prognosis in sufferers of breast carcinoma. The relationship between MUC1 and CREB3L4 is favorable and suggests it has utility as a predictor factor and breast carcinoma targets for therapy (Jing et al., 2019). MUC1 expression is located near the lumen on the apex edges of typical secretory epithelial tissue. However, muc1 is surface-expressed across cancer cells because they have lost their polarity (Kufe, 2009). *Rhodomirtus tomentosa*, at its maximum

dosage, has been shown to inhibit MUC1 expression in both blood serum and breast histology. Apoptosis is triggered by several triggers, one of which is the intrinsic (mitochondrial) apoptotic pathway, in which MUC1 participates. The decreased stimulation of the natural apoptotic pathway mediated by MUC1 expression will impact the transmission of signals through the membrane to the mitochondria (Situmorang et al., 2022).

This work demonstrates that Haramonting can effectively preserve the expression of many biomarkers linked to breast cancer, such as Her2, IL33, EGFR, and MUC1. These indicators also have a function in controlling the apoptotic process. Activated T lymphocytes and mast cells secrete proinflammatory and proangiogenic cytokines, such as interleukin 3 (IL-3) and I nterleukin 33 (IL-33) (Fournié and Poupot, 2018). These cytokines have a vital function in promoting communication between cells of the innate and adaptive immune systems, as well as non-immune cells and tissues (Fournié and Poupot, 2018). Cytokines have a vital role in the development,

advancement, and control of cancer (Fournié and Poupot, 2018). The utilization of interleukin can be employed to improve immunotherapy, hence increasing effectiveness and reducing negative side effects (Fournié and Poupot, 2018). Bax, a member of the Bcl-2 protein family, plays a critical role in initiating the mitochondrial apoptotic pathway (Supruniuk and Radziejewska, 2021). In the context of breast cancer, it was found that MUC1 interacts with Bax, as reported by Supruniuk and Radziejewska (2021). Haramonting's antioxidants have the ability to reduce the expression of MUC1 in the mitochondria, resulting in the release of cytochrome c and ultimately causing cell death and reducing oxidative stress in breast cancer cells (Park et al., 2021). The expression of Her2 is implicated in aberrant Phosphoinositide 3-kinase (PI3K) pathways and endocrine responsiveness, including AKT and mTOR (English et al., 2013). Additionally, it engages with the RAS/RAF/MEK/MAPK pathway, a vital component for the proliferation, metabolism, and viability of breast cancer cells (English et al., 2013). The findings indicate that haramonting has the ability to restore tissue affected by cancer-causing substances by modulating multiple indicators associated with breast cancer. Additionally, haramonting can impact the expression and function of different cancer pathways and apoptosis.

5 Conclusion

Blood serum levels of SOD, MDA, and NGAL in rats induced to DMBA can be normalized with the help of *Rhodomirtus tomentosa*. Overexpression of Her2, IL33, EGFR, and MUC1 was reduced, and the histopathology of the mammary glands, which had previously shown heavy proliferation of epithelial cells with two or more layers of cells extending towards the ductal lumen, with varying epithelial sizes, improved at a dose of 300 mg/kg BW. The study determined that *Rhodomirtus tomentosa* possesses potential as a herbal remedy for molecular treatment of breast cancer. Therefore, it is possible to develop herbal remedies for breast cancer in the future by establishing a novel theory regarding the involvement of *Rhodomirtus tomentosa* in animal models of cervical cancer.

Data availability statement

The original contributions presented in the study are included in the article/Supplementary Materials, further inquiries can be directed to the corresponding author.

Ethics statement

The animal studies were approved by the USU FMIPA Medan Medical Research Ethics Committee approved the study (No. 0908/

KEPH-FMIPA/2023). The studies were conducted in accordance with the local legislation and institutional requirements. Written informed consent was obtained from the owners for the participation of their animals in this study.

Author contributions

PS: Conceptualization, Data curation, Formal Analysis, Funding acquisition, Investigation, Methodology, Project administration, Resources, Software, Supervision, Validation, Visualization, Writing—original draft, Writing—review and editing. SI: Methodology, Writing—original draft. RAS: Methodology, Writing—original draft, Conceptualization, Data curation, Formal Analysis, Funding acquisition, Investigation, Project administration, Resources, Software, Supervision, Validation, Visualization, Writing—review and editing. RMS: Conceptualization, Investigation, Software, Writing—original draft, Writing—review and editing. AN: Project administration, Validation, Writing—original draft, Writing—review and editing. AI: Methodology, Supervision, Writing—original draft, Writing—review and editing.

Funding

The author(s) declare financial support was received for the research, authorship, and/or publication of this article. This research is supported by the Education Fund Management Institute (LPDP) through the Research and Innovation Scheme for Advanced Indonesia (RIIM) via the National Research and Innovation Agency (BRIN) with contract numbers 78/IV/KS/05/2023 and 152/UN5.2.3. 1/PPM/2023.

Conflict of interest

The authors declare that the research was conducted in the absence of any commercial or financial relationships that could be construed as a potential conflict of interest.

Publisher's note

All claims expressed in this article are solely those of the authors and do not necessarily represent those of their affiliated organizations, or those of the publisher, the editors and the reviewers. Any product that may be evaluated in this article, or claim that may be made by its manufacturer, is not guaranteed or endorsed by the publisher.

References

- Arendt, L. M., and Kuperwasser, C. (2015). Form and function: how estrogen and progesterone regulate the mammary epithelial hierarchy. *J. Mammary Gland. Biol. Neoplasia* 20 (1-2), 9–25. doi:10.1007/s10911-015-9337-0
- Arnold, M., Morgan, E., Rungay, H., Mafra, A., Singh, D., Laversanne, M., et al. (2022). Current and future burden of breast cancer: global statistics for 2020 and 2040. *Breast* 66, 15–23. doi:10.1016/j.breast.2022.08.010
- Bailey, C., and Vergoten, G. (2021). Anticancer properties and mechanism of action of oblongifolin C, guttiferone K, and related polyphenylated acylphloroglucinols. *Nat. Prod. Bioprospect* 11 (6), 629–641. doi:10.1007/s13659-021-00320-1
- Broadley, K., Larsen, L., Herst, P. M., Smith, R. A., Berridge, M. V., and McConnell, M. J. (2011). The novel phloroglucinol PMT7 kills glycolytic cancer cells by blocking autophagy and sensitizing to nutrient stress. *J. Cell Biochem.* 112 (7), 1869–1879. doi:10.1002/jcb.23107

- Candido, S., Maestro, R., Polesel, J., Catania, A., Maira, F., Signorelli, S. S., et al. (2014). Roles of neutrophil gelatinase-associated lipocalin (NGAL) in human cancer. *Oncotarget* 5 (6), 1576–1594. doi:10.18632/oncotarget.1738
- Ding, X., Qu, X., Fan, Y., Che, X., Qu, J., Xu, L., et al. (2014). Trastuzumab and oxaliplatin exhibit a synergistic antitumor effect in HER2-positive gastric cancer cells. *Anticancer Drugs* 25 (3), 315–322. doi:10.1097/CAD.0000000000000048
- English, D. P., Roque, D. M., and Santin, A. D. (2013). HER2 expression beyond breast cancer: therapeutic implications for gynecologic malignancies. *Mol. Diagn. Ther.* 17 (2), 85–99. doi:10.1007/s40291-013-0024-9
- Fournié, J. J., and Pouput, M. (2018). The pro-tumorigenic IL-33 involved in antitumor immunity: a yin and yang cytokine. *Front. Immunol.* 26 (9), 2506. doi:10.3389/fimmu.2018.02506
- Furukawa, S., Moriyama, M., Miyake, K., Nakashima, H., Tanaka, A., Maehara, T., et al. (2017). Interleukin-33 produced by M2 macrophages and other immune cells contributes to the Th2 immune reaction of IgG4-related disease. *Sci. Rep.* 13, 42413. doi:10.1038/srep42413
- Gao, X., Wang, X., Yang, Q., Zhao, X., Wen, W., Li, G., et al. (2015). Tumoral expression of IL-33 inhibits tumor growth and modifies the tumor microenvironment through CD8+ T and NK cells. *J. Immunol.* 194 (1), 438–445. doi:10.4049/jimmunol.1401344
- Gondhowiardjo, S., Christina, N., Ganapati, N. P. D., Hawariy, S., Radityamurti, F., Jayalie, V. F., et al. (2021). Five-year cancer epidemiology at the national referral hospital: hospital-based cancer registry data in Indonesia. *JCO Glob. Oncol.* 7, 190–203. doi:10.1200/GO.20.00155
- Gusti, A. M. T., Qusti, S. Y., Alshammari, E. M., Toraih, E. A., and Fawzy, M. S. (2021). Antioxidants-related superoxide dismutase (SOD), catalase (CAT), glutathione peroxidase (GPX), glutathione-S-transferase (gst), and nitric oxide synthase (NOS) gene variants analysis in an obese population: a preliminary case-control study. *Antioxidants (Basel)* 10 (4), 595. doi:10.3390/antiox10040595
- Gutierrez, C., and Schiff, R. (2011). HER2: biology, detection, and clinical implications. *Arch. Pathol. Lab. Med.* 135 (1), 55–62. doi:10.1043/2010-0454-RAR.1
- Ilyas, S., Hutahaean, S., Rosidah, R., and Situmorang, P. C. (2020). Effects of nanoherbal haramonting (*Rhodomyrtus tomentosa*) and extra virgin olive oil on histology of liver and kidney of preeclamptic rats. *Pak. J. Biol. Sci.* 23, 1629–1635. doi:10.3923/pjbs.2020.1629.1635
- Ilyas, S., and Situmorang, P. C. (2021). Role of heat shock protein 70 (HSP-70) after giving nano herbal haramonting (*Rhodomyrtus tomentosa*) in preeclamptic rats. *Pak. J. Bio. Sci.* 24, 139–145. doi:10.3923/pjbs.2021.139.145
- Iqbal, N. (2014). Human epidermal growth factor receptor 2 (HER2) in cancer: overexpression and therapeutic implications. *Mol. Biol. Int.* 2014, 852748. doi:10.1155/2014/852748
- Irianti, E., Ilyas, S., Hutahaean, S., Rosidah, R., and Situmorang, P. C. (2020). Placental histological on preeclamptic rats (*Rattus norvegicus*) after administration of nanoherbal haramonting (*Rhodomyrtus tomentosa*). *Res. J. Pharm. Tech.* 13 (8), 3879–3882. doi:10.5958/0974-360X.2020.00686.1
- Jing, X., Liang, H., Hao, C., Yang, X., and Cui, X. (2019). Overexpression of MUC1 predicts poor prognosis in patients with breast cancer. *Oncol. Rep.* 41 (2), 801–810. doi:10.3892/or.2018.6887
- Krishnamurti, U., and Silverman, J. F. (2014). HER2 in breast cancer: a review and update. *Adv. Anat. Pathol.* 21 (2), 100–107. doi:10.1097/PAP.0000000000000015
- Kufe, D. W. (2009). Mucins in cancer: function, prognosis, and therapy. *Nat. Rev. Cancer* 9 (12), 874–885. doi:10.1038/nrc2761
- Lin, C. H., Yang, P. J., Lin, S. H., Yeh, K. T., Tsao, T. C., Chen, Y. E., et al. (2020). Association between *EGFR* gene mutation and antioxidant gene polymorphism of non-small-cell lung cancer. *Diagn. (Basel)* 10 (9), 692. doi:10.3390/diagnostics10090692
- Liou, G. Y., and Storz, P. (2010). Reactive oxygen species in cancer. *Free Radic. Res.* 44 (5), 479–496. doi:10.3109/10715761003667554
- Maeda, T., Hiraki, M., Jin, C., Rajabi, H., Tagde, A., Alam, M., et al. (2018). MUC1-C induces PD-L1 and immune evasion in triple-negative breast cancer. *Cancer Res.* 78 (1), 205–215. doi:10.1158/0008-5472.CAN-17-1636
- Masuda, H., Zhang, D., Bartholomeusz, C., Doihara, H., Hortobagyi, G. N., and Ueno, N. T. (2012). Role of epidermal growth factor receptor in breast cancer. *Breast Cancer Res. Treat.* 136 (2), 331–345. doi:10.1007/s10549-012-2289-9
- Moo, T. A., Sanford, R., Dang, C., and Morrow, M. (2018). Overview of breast cancer therapy. *Pet. Clin.* 13 (3), 339–354. doi:10.1016/j.cpet.2018.02.006
- Mussa, A., Mohd Idris, R. A., Ahmed, N., Ahmad, S., Murtadha, A. H., Tengku Din, T. A. D. A., et al. (2022). High-dose vitamin C for cancer therapy. *Pharm. (Basel)* 3 (6), 711. doi:10.3390/ph15060711
- Nita, M., and Grzybowski, A. (2016). The role of the reactive oxygen species and oxidative stress in the pathomechanism of the age-related ocular diseases and other pathologies of the anterior and posterior eye segments in adults. *Oxid. Med. Cell Longev.* 2016, 3164734. doi:10.1155/2016/3164734
- Park, J. A., Park, S., Choi, J. K., Han, M. K., and Lee, Y. (2021). Inhibition of MUC1-C increases ROS and cell death in mouse embryonic stem cells. *Int. J. Stem Cells* 30 (2), 180–190. doi:10.15283/ijsc20089
- Pirpour Tazehkand, A., Akbarzadeh, M., Velaie, K., Sadeghi, M. R., and Samadi, N. (2018). The role of Her2-Nrf2 axis in induction of oxaliplatin resistance in colon cancer cells. *Biomed. Pharmacother.* 103, 755–766. doi:10.1016/j.biopha.2018.04.105
- Ren, J., Agata, N., Chen, D., Li, Y., Yu, W. H., Huang, L., et al. (2004). Human MUC1 carcinoma-associated protein confers resistance to genotoxic anticancer agents. *Cancer Cell* 5 (2), 163–175. doi:10.1016/s1535-6108(04)00020-0
- Rumahorbo, C. G. P., Situmorang, P. C., Zagoto, E. R. M. P., Nisfa, L., and Hasanah, U. (2023). Effects of micro-colloidal *Rhodomyrtus tomentosa* on MMP9, GLUT-1, and IL-1 β expression in *Rattus norvegicus* cervical cancer. *J. Pharm. Pharmacogn. Res.* 11 (3), 537–546. doi:10.56499/jppres23.1618_11.3.537
- Sen, S., Godwin, Z. R., Palmieri, T., Greenhalgh, D., Steele, A. N., and Tran, N. K. (2015). Whole blood neutrophil gelatinase-associated lipocalin predicts acute kidney injury in burn patients. *J. Surg. Res.* 196 (2), 382–387. doi:10.1016/j.jss.2015.03.033
- Simanullang, R. H., Situmorang, P. C., Ginting, L., Tarigan, E. R., Syahputra, R. A., Chairunisa, C., et al. (2022b). PDGF-B and IL-18 expressions on carcinoma cervical by *Rhodomyrtus tomentosa*. *Pak. J. Biol. Sci.* 25 (11), 986–992. doi:10.3923/pjbs.2022.986.992
- Simanullang, R. H., Situmorang, P. C., Siahaan, J. M., Widjaja, S. S., and Mutiara, M. (2022a). Effects of *Zanthoxylum acanthopodium* on MMP-9 and GLUT-1 expression and histology changes in rats with cervical carcinoma. *Pharmacia* 69 (4), 911–920. doi:10.3897/pharmacia.69.e89368
- Situmorang, P. C., Ilyas, S., Hutahaean, S., and Rosidah, R. (2021a). Components and acute toxicity of nano herbal haramonting (*Rhodomyrtus tomentosa*). *J. Herbméd Pharmacol.* 10, 139–148. doi:10.34172/jhp.2021.15
- Situmorang, P. C., Ilyas, S., Hutahaean, S., and Rosidah, R. (2021b). Histological changes in placental rat apoptosis via FasL and cytochrome c by the nano-herbal *Zanthoxylum acanthopodium*. *Saudi J. Bio Sci.* 28 (5), 3060–3068. doi:10.1016/j.sjbs.2021.02.047
- Situmorang, P. C., Ilyas, S., Siahaan, D. A. S., Restuati, M., Sari, E. R., Chairunisa, C., et al. (2022). Effect of *Rhodomyrtus tomentosa* Hassk. on HIF1 α and VEGF expressions on hypertension placental. *J. Pharm. Pharmacogn. Res.* 10 (6), 1076–1086. doi:10.56499/jppres22.1517_10.6.1076
- Situmorang, P. C., Ilyas, S., Syahputra, R. A., Nugraha, A. P., Putri, M. S. S., and Rumahorbo, C. G. P. (2024). *Rhodomyrtus tomentosa* (Aiton) Hassk. (haramonting) protects against alveolar-exposed pulmo damage in rats: mechanistic interleukins. *Front. Pharmacol.* 15, 1343936. doi:10.3389/fphar.2024.1343936
- Situmorang, P. C., Simanullang, R. H., Syahputra, R. A., Hutahaean, M. M., Sembiring, H., Nisfa, L., et al. (2023). Histological analysis of TGF β 1 and VEGFR expression in cervical carcinoma treated with *Rhodomyrtus tomentosa*. *Pharmacia* 70 (1), 217–223. doi:10.3897/pharmacia.70.e96811
- Supruniuk, K., and Radziejewska, I. (2021). MUC1 is an oncoprotein with a significant role in apoptosis (Review). *Int. J. Oncol.* 59 (3), 68. doi:10.3892/ijo.2021.5248
- Tayeh, M., Nilwaragoon, S., Mahabusarakum, W., and Watanapokasin, R. (2017). Anti-metastatic effect of rhodomyrtone from *Rhodomyrtus tomentosa* on human skin cancer cells. *Int. J. Oncol.* 50, 1035–1043. doi:10.3892/ijo.2017.3845
- Thomas, R., and Weihua, Z. (2019). Rethink of EGFR in cancer with its kinase independent function on board. *Front. Oncol.* 23 (9), 800. doi:10.3389/fonc.2019.00800
- Ulaner, G. A., Riedl, C. C., Dickler, M. N., Jhaveri, K., Pandit-Taskar, N., and Weber, W. (2016). Molecular imaging of biomarkers in breast cancer. *J. Nucl. Med.* 57 (Suppl. 1), 53S–9S. doi:10.2967/jnumed.115.157909
- Vasanthakumar, A., and Kallies, A. (2019). Interleukin (IL)-33 and the IL-1 family of cytokines-regulators of inflammation and tissue homeostasis. *Cold Spring Harb. Perspect. Biol.* 11 (3), a028506. doi:10.1101/cshperspect.a028506
- Vo, T. S., and Ngo, D. H. (2019). The health beneficial properties of *Rhodomyrtus tomentosa* as potential functional food. *Biomolecules* 9 (2), 76. doi:10.3390/biom9020076
- Wasmer, M. H., and Krebs, P. (2017). The role of IL-33-dependent inflammation in the tumor microenvironment. *Front. Immunol.* 9 (7), 682. doi:10.3389/fimmu.2016.00682
- Wunnoo, S., Bilhman, S., Amnuaikit, T., Ontong, J. C., Singh, S., Auepemkiate, S., et al. (2021). Rhodomyrtone as a new natural antibiotic isolated from *Rhodomyrtus tomentosa* leaf extract: a clinical application in the management of acne vulgaris. *Antibiot. (Basel)* 10 (2), 108. doi:10.3390/antibiotics10020108
- Yuliastuti, F., Andayani, T. M., Endarti, D., and Kristina, S. A. (2023). Breast, cervical, and lung cancer: a comparison of real healthcare costs and INA-CBGs rates in the era of national health insurance. *Pharm. Pract. (Granada)* 21 (1), 2768. doi:10.18549/PharmPract.2023.1.2768
- Zakaria, Z., Zulkifle, M. F., Wan Hasan, W., Azhari, A. K., Abdul Raub, S. H., Eswaran, J., et al. (2019). Epidermal growth factor receptor (EGFR) gene alteration and protein overexpression in Malaysian triple-negative breast cancer (TNBC) cohort. *Oncotargets Ther.* 20 (12), 7749–7756. doi:10.2147/OTT.S214611
- Zhang, X., Chen, W., Zeng, P., Xu, J., and Diao, H. (2022). The contradictory role of interleukin-33 in immune cells and tumor immunity. *Cancer Manag. Res.* 21 (12), 7527–7537. doi:10.2147/CMAR.S262745